

STANDFOR SURGICAL

DENTAL Instruments

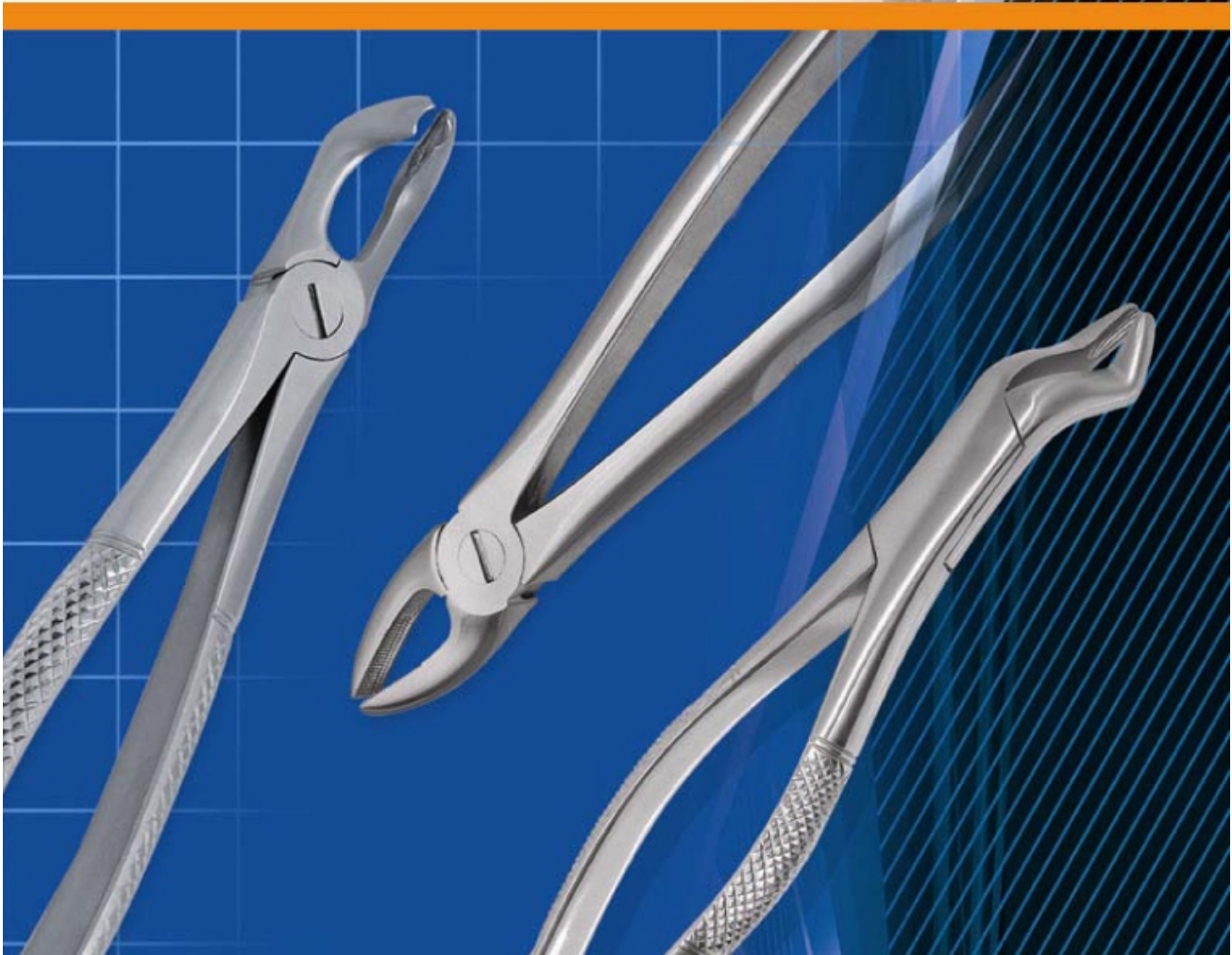

Web: rmasifshan@gmail.com WhatsApp# +923316091300

STANDFOR SURGICAL



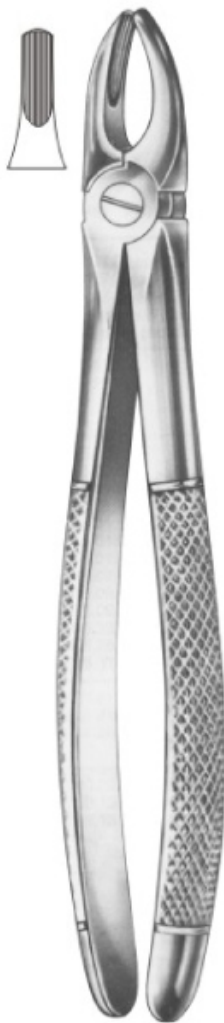

S-0001-01
Fig. 1
obere Schneide- und Eckzähne
upper centrals and canines



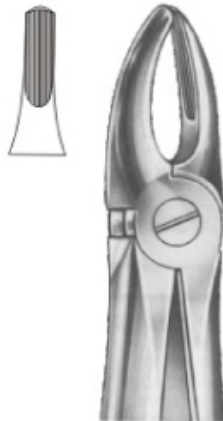

S-0002-02
Fig. 2
obere Schneide- und Eckzähne
upper laterals and canines



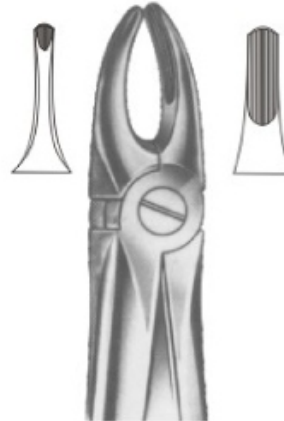

S-0003-03
Fig. 3
obere Schneide- und Eckzähne
upper incisors and canines



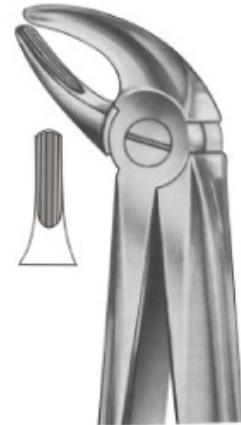

S-0004-04
Fig. 4
untere Schneide- und Eckzähne
lower incisors and canines



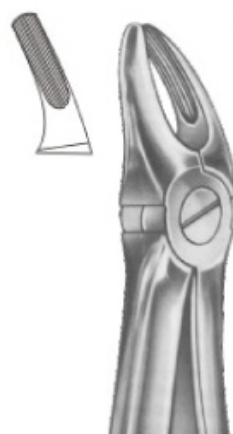

S-0005-07
Fig. 7
obere prämolaren
upper premolars



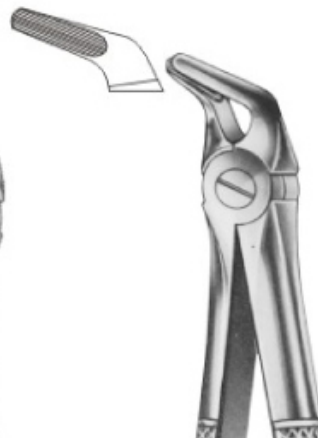

S-0006-08
Fig. 8
untere prämolaren
lower premolars



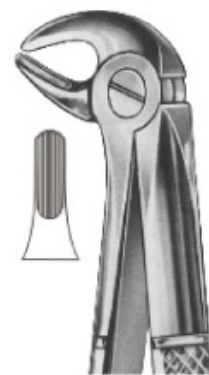

S-0007-13
Fig. 13
untere prämolaren
lower premolars

Web: rmasifshan@gmail.com

WhatsAp# +923316091300

STANDFOR SURGICAL



S-0008-17
Fig. 17
obere Molaren, rechts
upper molars, right



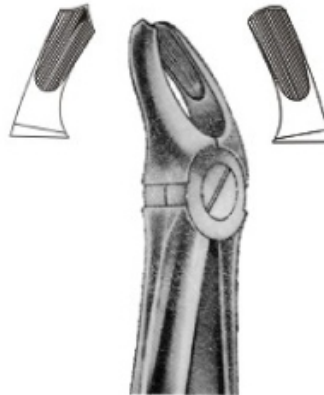

S-0009-18
Fig. 18
obere Molaren, links
upper molars, left



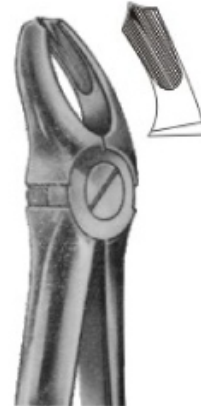

S-0009-18A
Fig. 18A
obere Molaren
upper molars



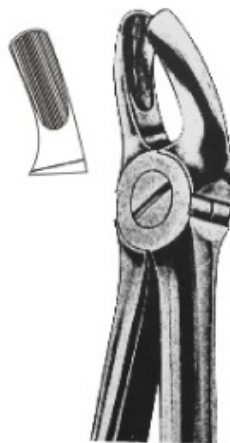

S-0009-18B
Fig. 18B
obere Molaren
upper molars



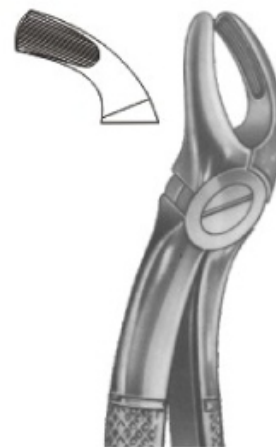

S-0010-19
Fig. 19
obere dritte Molaren
upper third molars

Web: rmasifshan@gmail.com

WhatsAp# +923316091300

STANDFOR SURGICAL



S-0011-20
Fig. 20
untere dritte Molaren
lower third molars



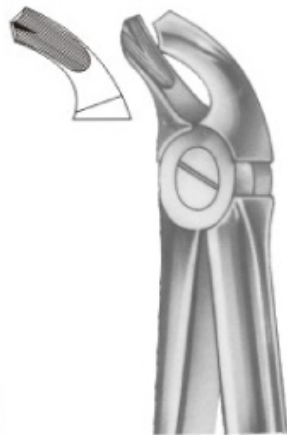

S-0012-21
Fig. 21
untere Molaren
lower molars



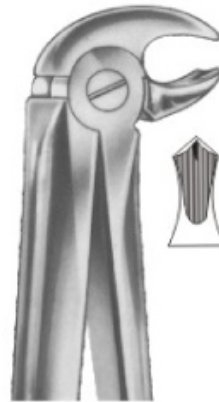

S-0013-22
Fig. 22
untere Molaren
lower molars



S-0013-22A
Fig. 22A
untere Molaren
lower molars



S-0013-22G
Fig. 22G
untere Molaren
lower molars



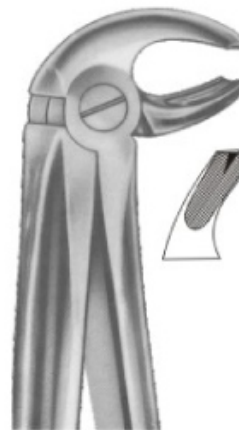

S-0014-23
Fig. 23
untere Molaren, rechts
lower molars, right



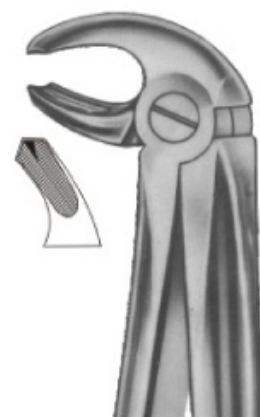

S-0015-24
Fig. 24
untere Molaren, links
lower molars, left

Web: rmasifshan@gmail.com

WhatsAp# +923316091300

STANDFOR SURGICAL



S-0016-29
Fig. 29

obere Schneidezähne und Wurzeln
upper incisors and roots



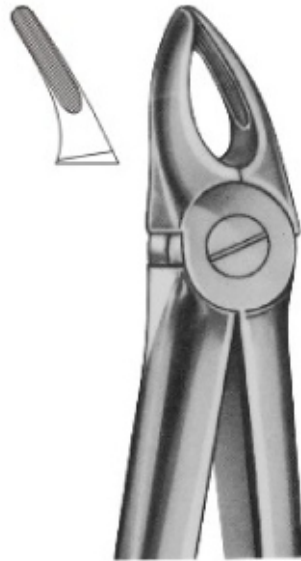

S-0017-30
Fig. 30

obere Wurzeln
upper roots



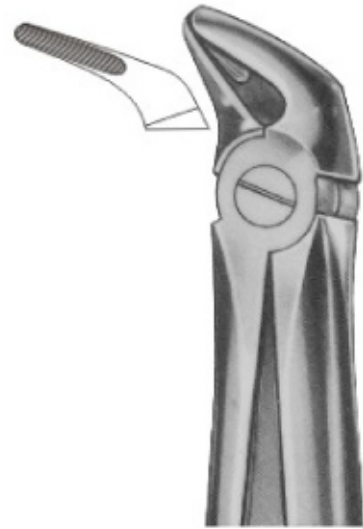

S-0018-31
Fig. 31

Untere Wurzeln
lower roots



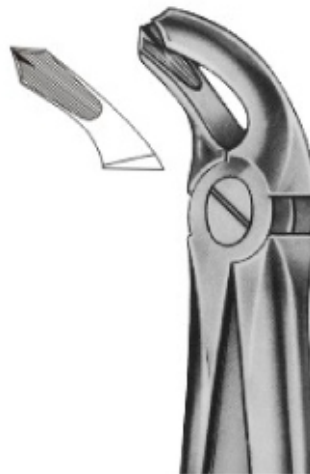

S-0019-32
Fig. 32

Untere Molaren
lower molars

STANDFOR SURGICAL



S-0020-33
Fig. 33
untere Wurzeln, beide seiten
lower roots, either side



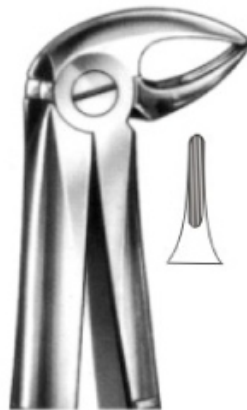

S-0020-33A
Fig. 33A
untere Wurzeln, beide seiten
lower roots, either side



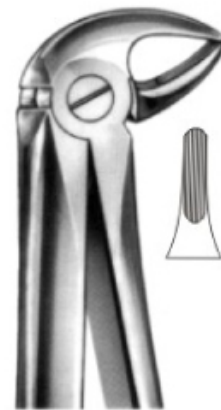

S-0020-33B
Fig. 33B
untere Wurzeln
lower roots



S-0020-01
Fig. 33 1/2
untere Wurzeln
lower roots



S-0020-33L
Fig. 33L
untere Wurzeln
lower roots

STANDFOR SURGICAL



S-0021-41
Fig. 41
untere Wurzeln
lower roots



S-0022-44
Fig. 44
obere Wurzeln
upper roots



S-0023-48
Fig. 48
untere Wurzeln
lower roots



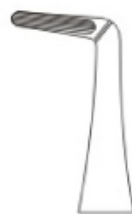

S-0024-45
Fig. 45
obere Wurzeln
upper roots



S-0025-49
Fig. 49
untere Wurzeln
lower roots

S-0026-50
Fig. 50
untere Wurzeln
lower roots

Web: rmasifshan@gmail.com

WhatsAp# +923316091300

STANDFOR SURGICAL



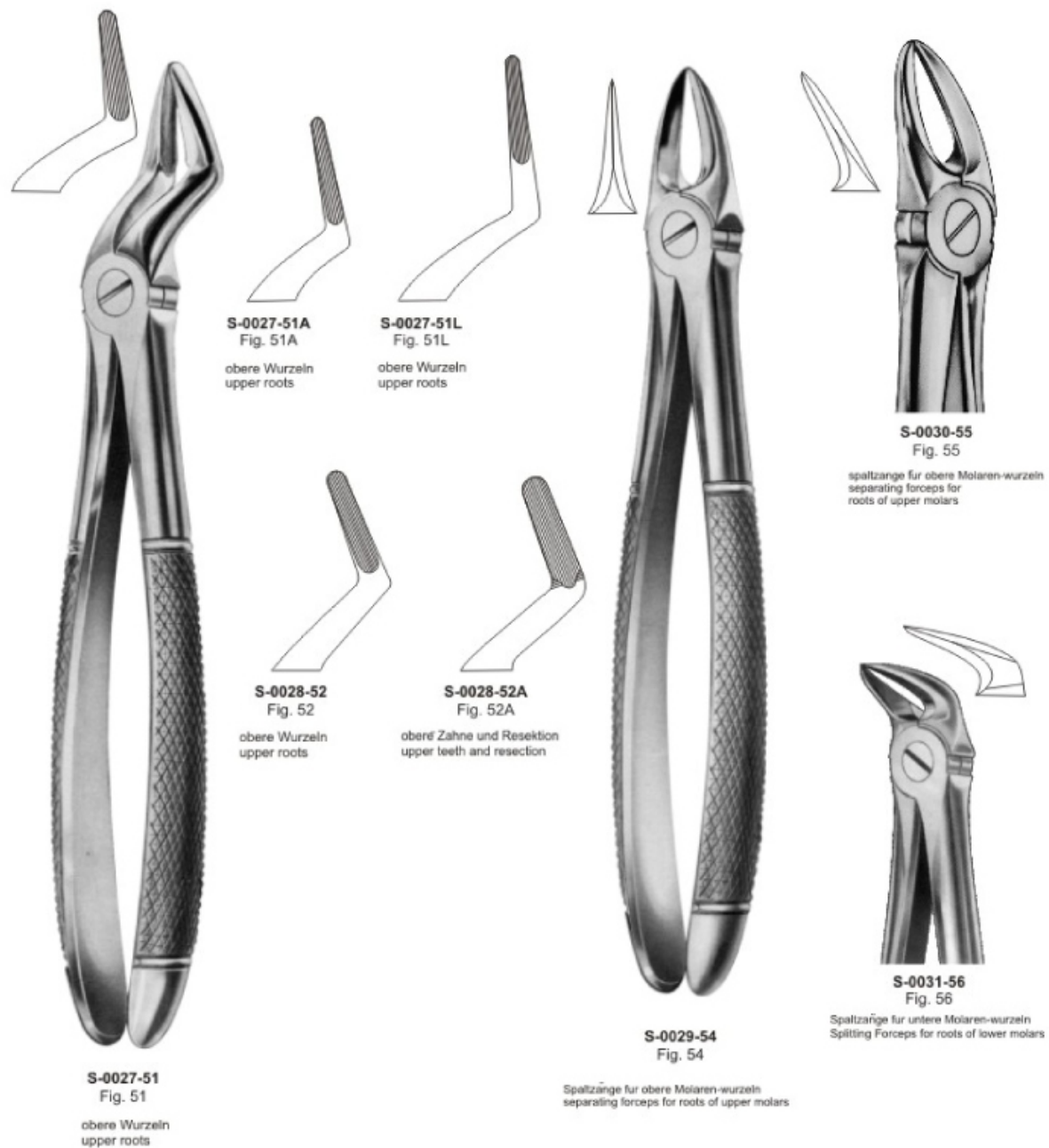

Web: rmasifshan@gmail.com

WhatsAp# +923316091300

STANDFOR SURGICAL



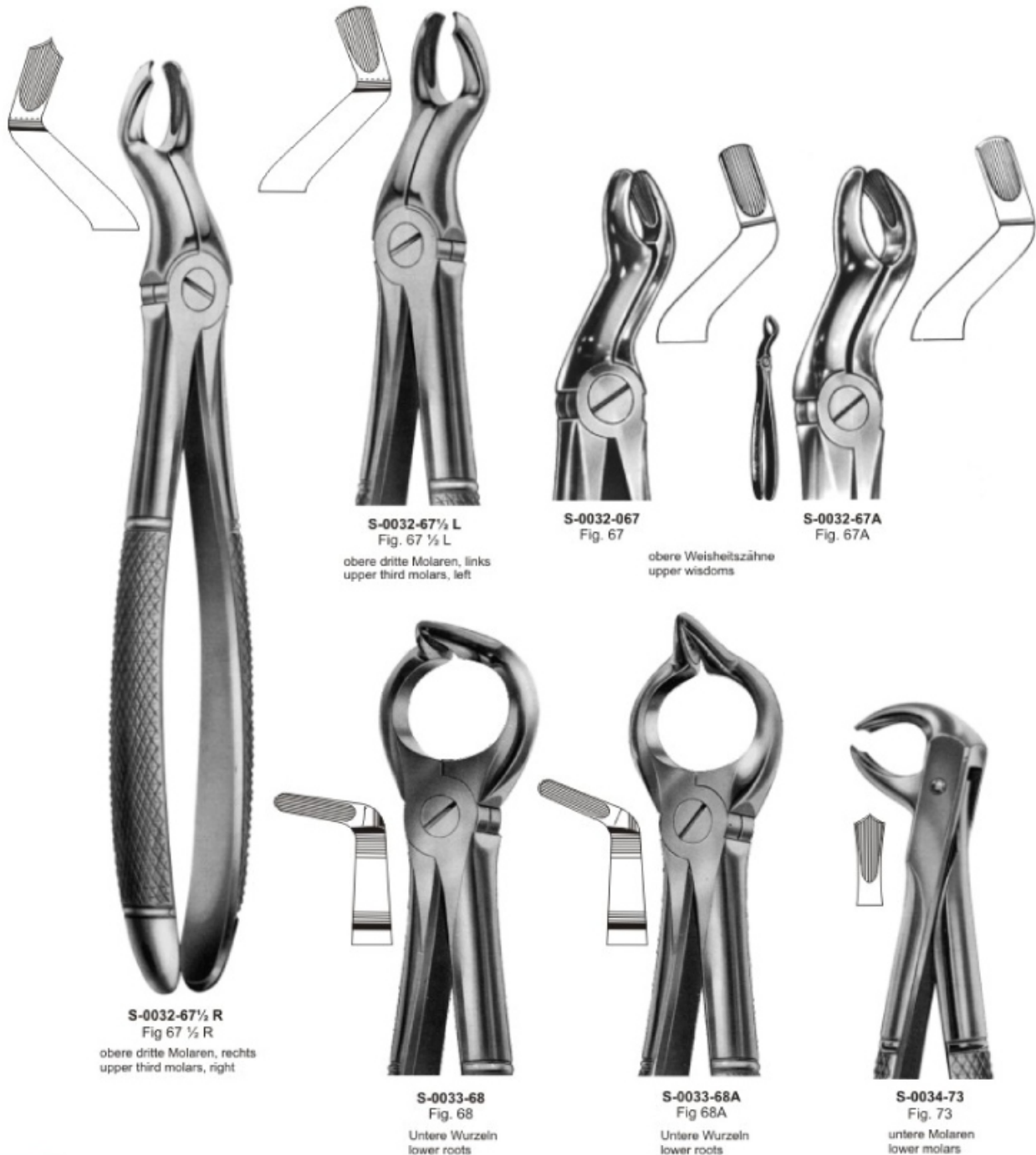

Web: rmasifshan@gmail.com

WhatsAp# +923316091300

STANDFOR SURGICAL



S-0034-73A
Fig. 73A
untere Molaren
lower molars



S-0034-73B
Fig. 73B
untere Molaren, für Kinder
lower molars, for children



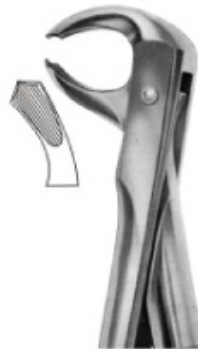

S-0034-73L
Fig. 73L
untere Wurzeln, links
lower roots, left



S-0034-73K
Fig. 73K
untere Molaren, für Kinder
lower molars, for children



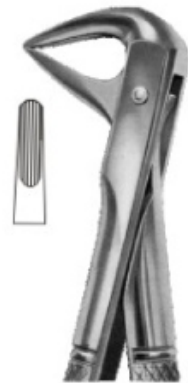

S-0035-74
Fig. 74
untere Wurzeln
lower roots



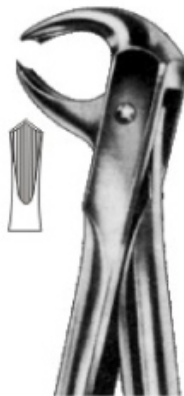

S-0034-73S
Fig. 73S
untere Molaren
lower molars
molares inferiores
molaires inferieures
molari inferiori



S-0034-73R
Fig. 73R
untere Wurzeln, rechts
lower roots, right



S-0035-74D
Fig. 74D
untere Wurzeln
lower roots

Web: rmasifshan@gmail.com

WhatsAp# +923316091300

STANDFOR SURGICAL



S-0035-74M
Fig. 74M
Untere Wurzeln
lower roots



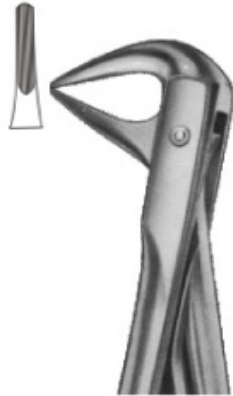

S-0035-74N
Fig. 74N
Untere Wurzeln
lower roots



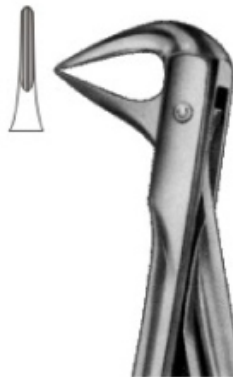

S-0035-74NX
Fig. 74NX
Untere Wurzeln und engstehende
schneidezähne
lower roots and crowded incisors



S-0036-75
Fig. 75
untere Premolaren
lower premolars



S-0037-76N
Fig. 76N
obere Wurzeln
upper roots

S-0037-76
Fig. 76
obere Wurzeln
upper roots

Web: rmasifshan@gmail.com

WhatsAp# +923316091300

STANDFOR SURGICAL



S-0038-79
Fig. 79
untere Weisheitszähne
lower wisdoms



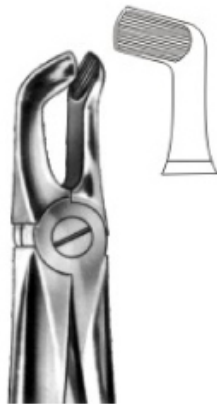

S-0038-79A
Fig. 79A
untere Weisheitszähne
lower wisdoms



S-0039-80
Fig. 80
obere Molaren Wurzeln
upper molars roots



S-0040-86A
Fig. 86A
untere Molaren
lower molars



S-0040-86B
Fig. 86B
untere Molaren
lower molars

S-0040-86C
Fig. 86C
untere Molaren
lower molars

Web: rmasifshan@gmail.com

WhatsAp# +923316091300

STANDFOR SURGICAL



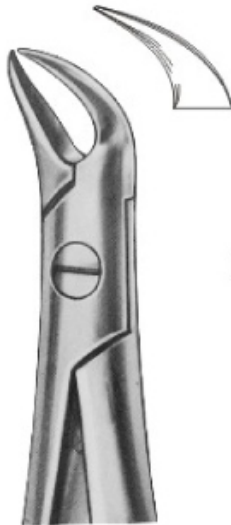

S-0041-87
Fig. 87

untere Molaren mit kariösen oder ab-
gebrochenen kronen (Kuhhornschnabel)
lower molars with decayed or



S-0044-92
Fig. 92

obere Molaren, rechts
upper right molars



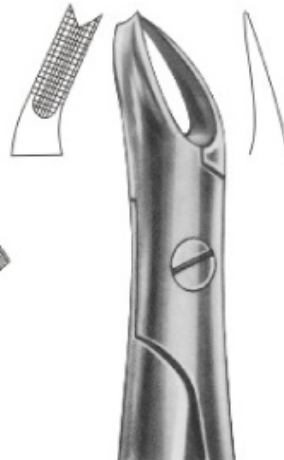

S-0042-89
Fig. 89

obere Molaren, rechts
upper right molars



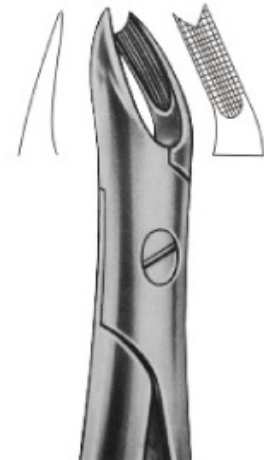

S-0043-90
Fig. 90

obere Molaren, links
upper left molars



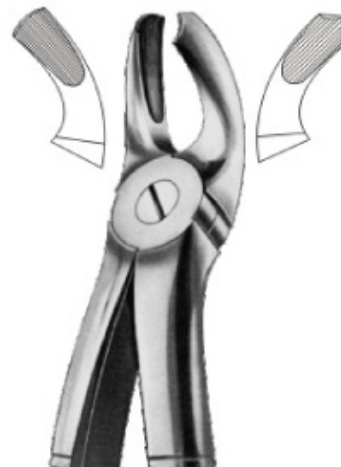

S-0045-93
Fig. 93

obere Molaren, links
upper left molars

Web: rmasifshan@gmail.com

WhatsAp# +923316091300

STANDFOR SURGICAL



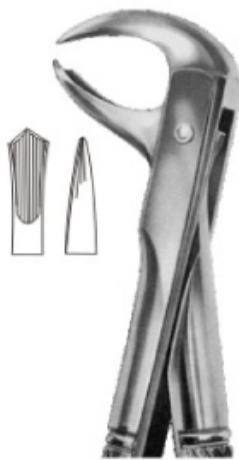

S-0046-99
Fig. 99
untere Molaren
lower molars



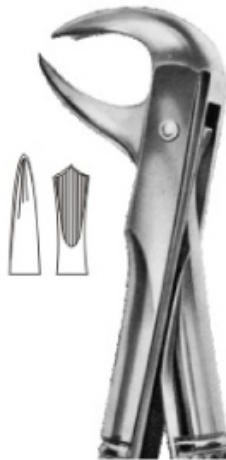

S-0046-99 1/2
Fig. 99 1/2
untere Molaren
lower molars



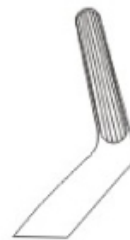

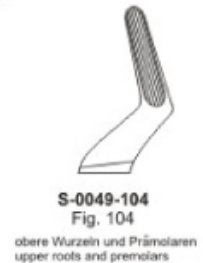

S-0049-104
Fig. 104
obere Wurzeln und Prämolaren
upper roots and premolars



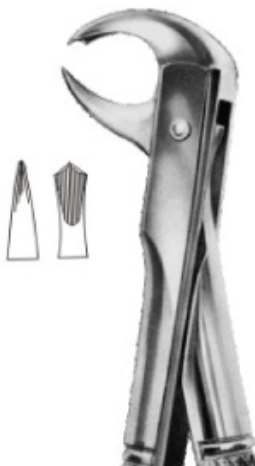

S-0046-99 1/4
Fig. 99 1/4
untere Molaren
lower molars



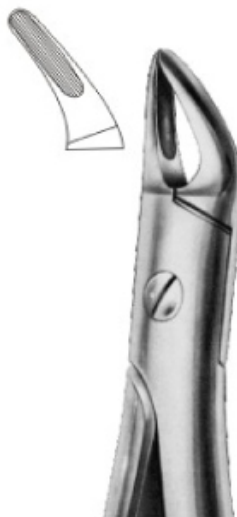

S-0047-100
Fig. 100
obere Wurzeln
upper roots



S-0048-101
Fig. 101
obere Wurzeln und Prämolaren
upper roots and premolars

Web: rmasifshan@gmail.com

WhatsAp# +923316091300

STANDFOR SURGICAL



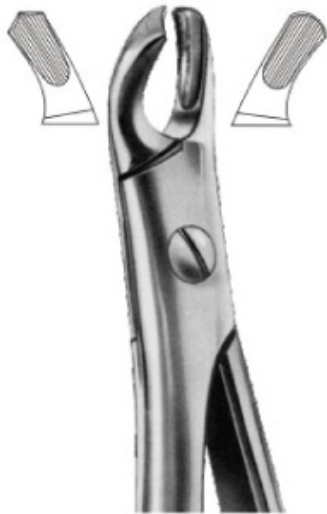

S-0050-102
Fig. 102
obere Molaren, rechts
upper right molars



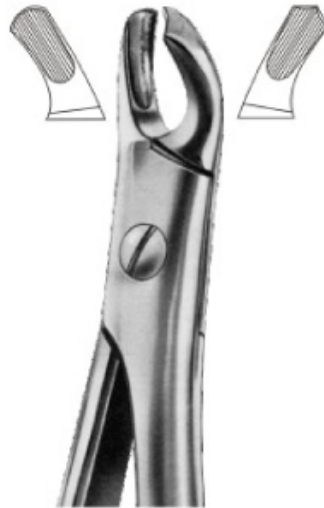

S-0051-103
Fig. 103
obere Molaren, links
upper left molars



S-0052-105
Fig. 105
untere Schneidezähne
lower incisors

S-0053-106
Fig. 106
untere Schneidezähne
lower incisors



S-0054-107
Fig. 107
obere Schneide- und Eckzähne
upper incisors and bicusps

STANDFOR SURGICAL



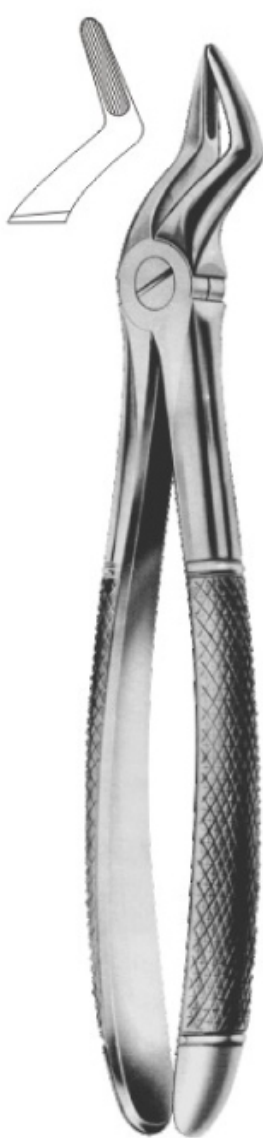

S-0055-112
Fig. 112
obere Wurzeln
upper roots



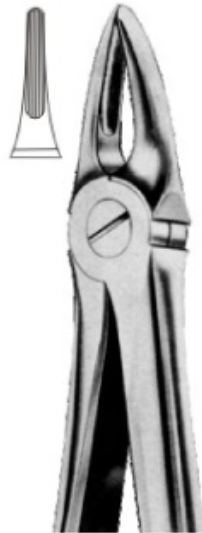

S-0056-113
Fig. 113
obere Wurzeln
upper roots



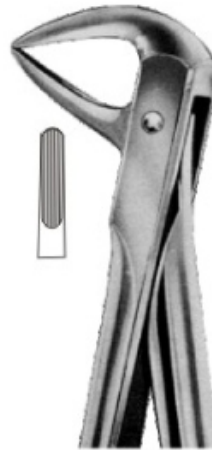

S-0057-114
Fig. 114
Untere Wurzeln
lower roots



S-0058-137
Fig. 137
untere Schneidezähne und Wurzeln
lower incisors and roots



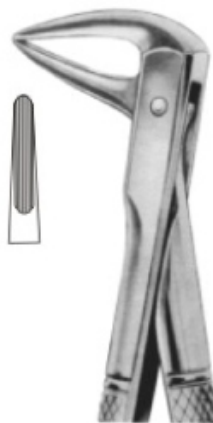

S-0059-143
Fig. 143
Untere Wurzeln
lower roots



S-0060-MDI
Fig. MD1
obere Schneide- Eckzähne und Wurzeln
upper incisors, bicuspsids and roots

Web:rmasifshan@gmail.com

WhatsAp#+923316091300

STANDFOR SURGICAL



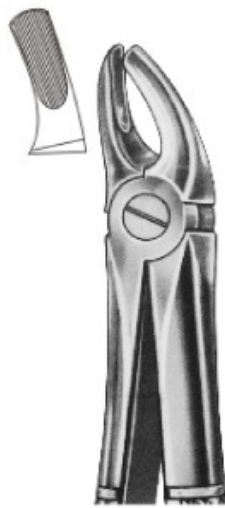

S-0060-MD2
Fig. MD2
obere Molaren
upper molars



S-0060-MD4
Fig. MD4
untere Molaren
lower molars



S-0061-01F
Felsch
obere Weisheitszähne
upper wisdoms



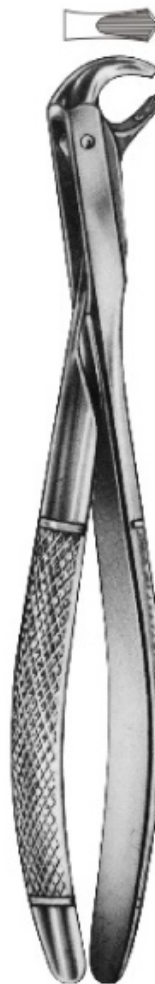

S-0062-01S
STIKSA
Fig. 1
untere Molaren und Weisheitszähne
lower molars and wisdoms



S-0062-02S
STIKSA
Fig. 2
untere Molaren, Weisheitszähne, Wurzeln
lower molars, wisdoms, roots



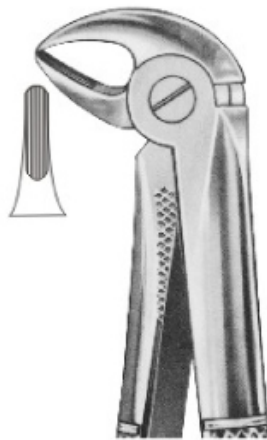

S-0060-MD3
Fig. MD3
untere Wurzeln, Schneide- und Eckzähne
lower roots, incisors and bicusps

Web:rmasifshan@gmail.com

WhatsAp#+923316091300

STANDFOR SURGICAL



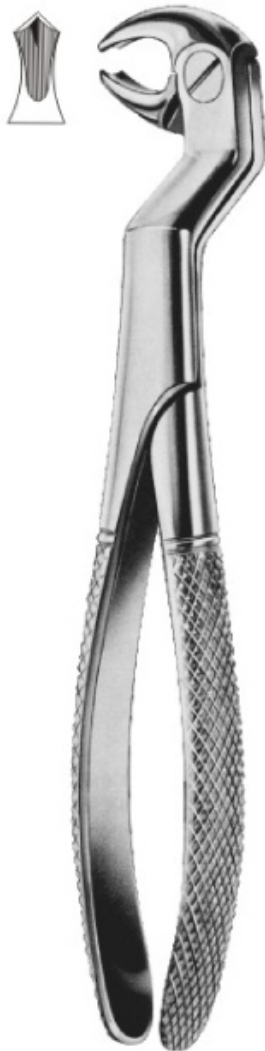

S-0063-22 1/2 L
Fig. 22 1/2 L
Wisdom router

untere Molaren und Weisheitszähne, links
lower molars and wisdoms, left



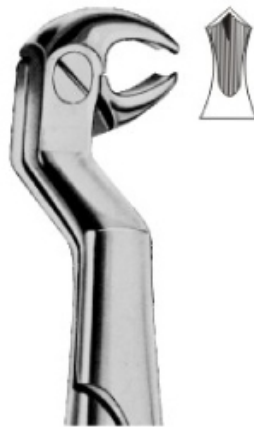

S-0063-22 1/2 R
Fig. 22 1/2 R
Wisdom-routerier

untere Molaren und Weisheitszähne, rechts
lower molars and wisdoms, right



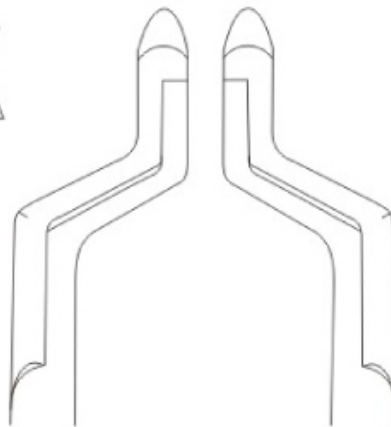

S-0064-33 1/2 L
Fig. 33 1/2 L
Wisdom-routerier

untere Molaren, Weisheitszähne, Wurzeln, links
lower molars, wisdoms, roots, left



S-0064-33 1/2 R
Fig. 33 1/2 R
Wisdom-routerier

untere Molaren, Weisheitszähne, Wurzeln, rechts
lower molars, wisdoms, roots, right

Web: rmasifshan@gmail.com

WhatsAp# +923316091300

STANDFOR SURGICAL



S-0065-13S
Fig. 13S
untere Prämolaren
lower premolars



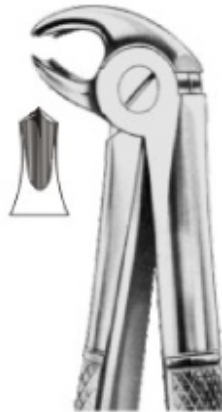

S-0066-22S
Fig. 22S
untere Molaren
lower molars



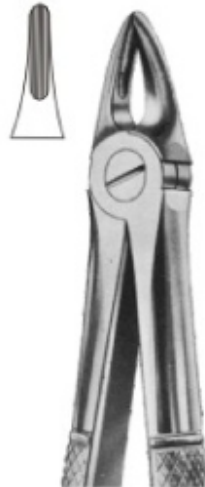

S-0067-29S
Fig. 29S
obere Wurzeln
upper roots



S-0068-30S
Fig. 30S
obere Wurzeln
upper roots



S-0069-33S
Fig. 33S
untere Wurzeln
lower roots



S-0070-37
Fig. 37
obere Schneide-und Eckzähne
upper incisors and canines



S-0071-38
Fig. 38
untere Schneide-und Eckzähne
lower incisors and canines

STANDFOR SURGICAL



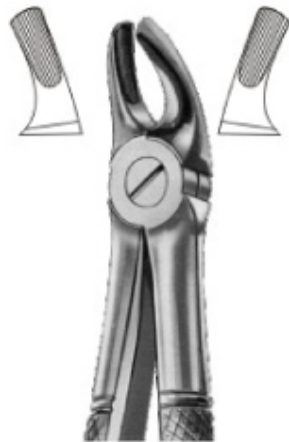

S-0072-39
Fig. 39
obere Molaren
upper molars



S-0072-39L
Fig. 39L
obere Molaren, links
upper molars, left



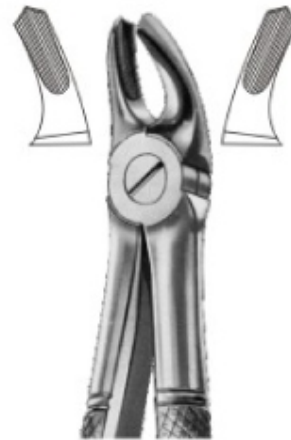

S-0072-39R
Fig. 39R
obere Molaren, rechts
upper molars, right



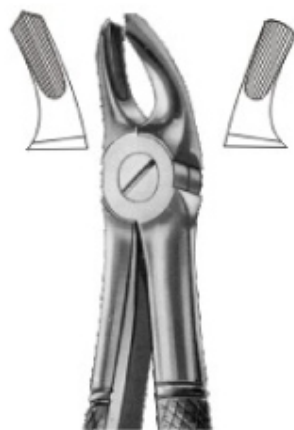

S-0072-39A
Fig. 39A
obere Molaren, rechts
upper molars, right



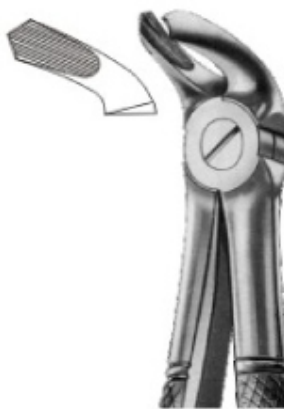

S-0073-40
Fig. 40
untere Molaren
lower molars



S-0074-51S
Fig. 51S
obere Wurzeln
upper roots

STANDFOR SURGICAL



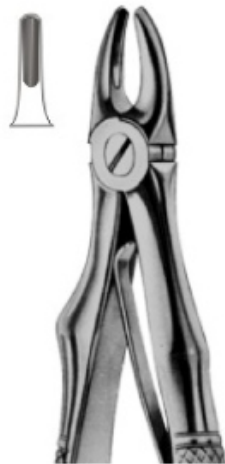

S-0075-1K
Fig. 1
obere Schneidezähne
upper incisors



S-0075-2K
Fig. 2
obere Prämolaren
upper premolars



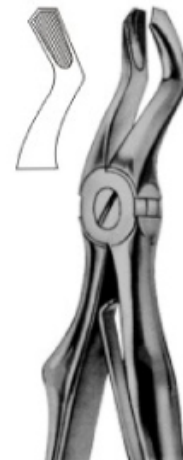

S-0075-3K
Fig. 3
obere Molaren
upper molars



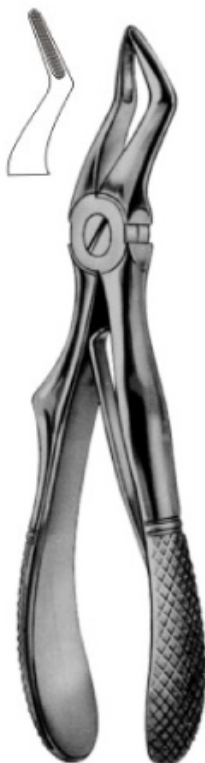

S-0075-4K
Fig. 4
obere Wurzeln
upper roots



S-0075-5K
Fig. 5
untere Schneidezähne
lower incisors



S-0075-6K
Fig. 6
untere Molaren
lower molars



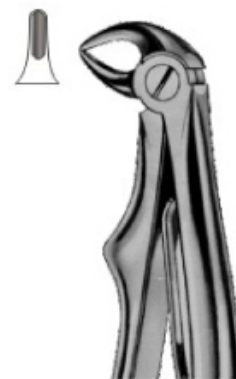

S-0075-7K
Fig. 7
untere Wurzeln
lower roots

Web:rmasifshan@gmail.com

WhatsAp#+923316091300

STANDFOR SURGICAL



S-0076-01
Fig. 1



S-0077-03
Fig. 3



S-0078-04
Fig. 4



S-0079-06
Fig. 6



S-0080-07
Fig. 7

Web: rmasifshan@gmail.com WhatsAp# +923316091300

STANDFOR SURGICAL



S-0081-158
Fig.158
Children's upper molars
universal



S-0082-159
Fig.159
Children's upper teeth
universal



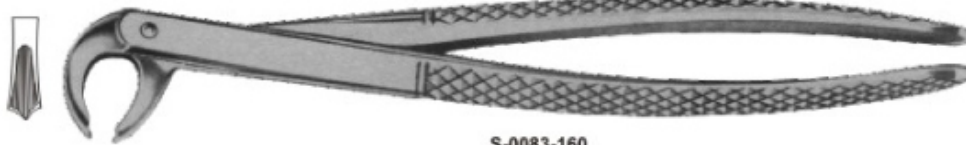

S-0083-160
Fig. 160
Children's lower molars
universal (Hawk's bill)



S-0084-161
Fig. 161
Children's lower centrals & roots



S-0085-162
Fig. 162
Children's upper centrals

S-0086-163
Fig.163
Children's upper centrals

STANDFOR SURGICAL



S-0087-37
Fig. 37
Children's upper incisors & canines



S-0088-39
Fig. 39
Children's upper molars
universal



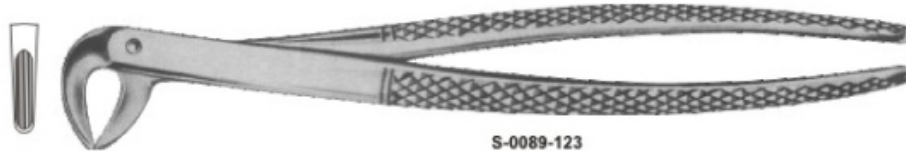

S-0089-123
Fig. 123
Children's lower teeth
universal

S-0090-138
Fig. 138
Children's upper
universal & roots



S-0091-157
Fig. 157
Children's upper
molars universal

STANDFOR SURGICAL



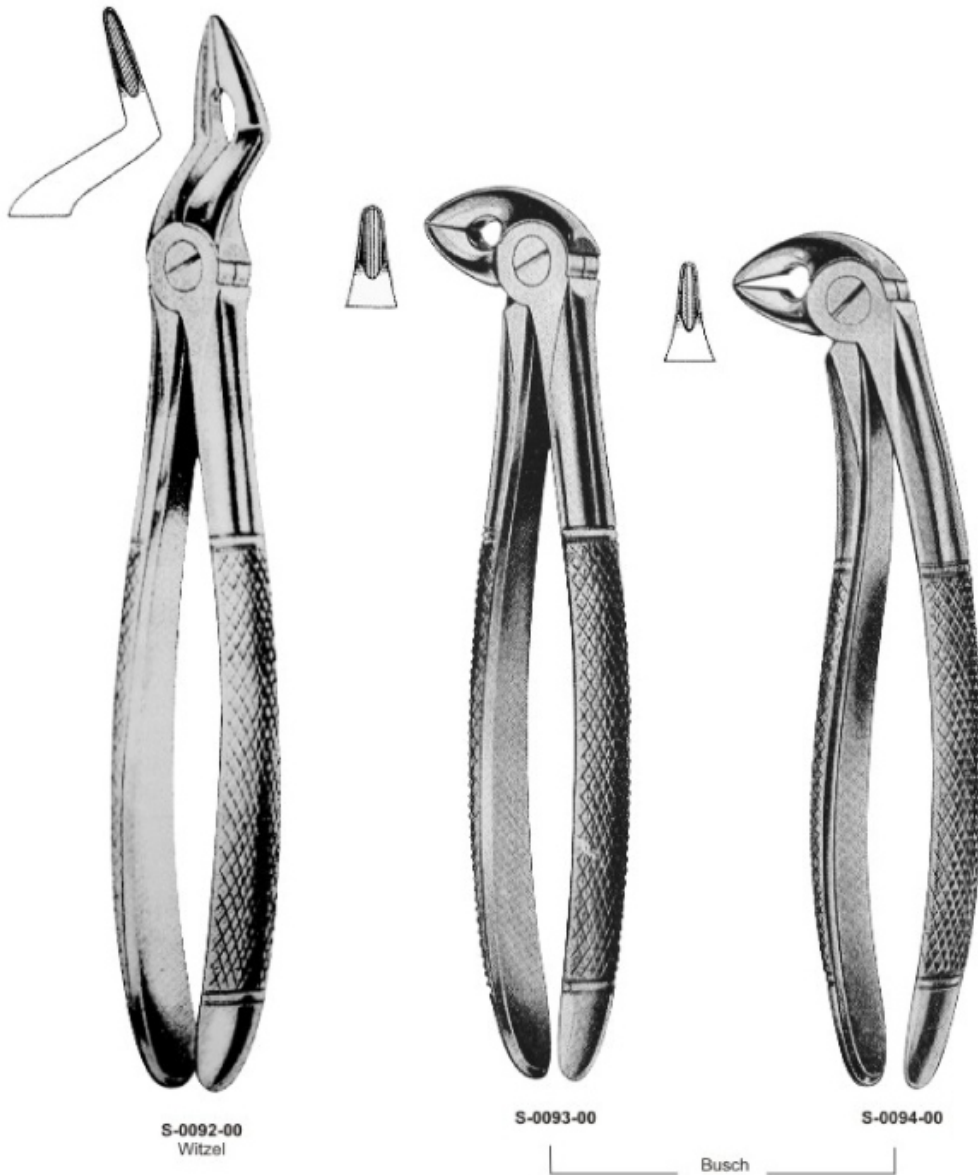

Web: rmasifshan@gmail.com WhatsApp# +923316091300

STANDFOR SURGICAL



S-0095-00
Hertz



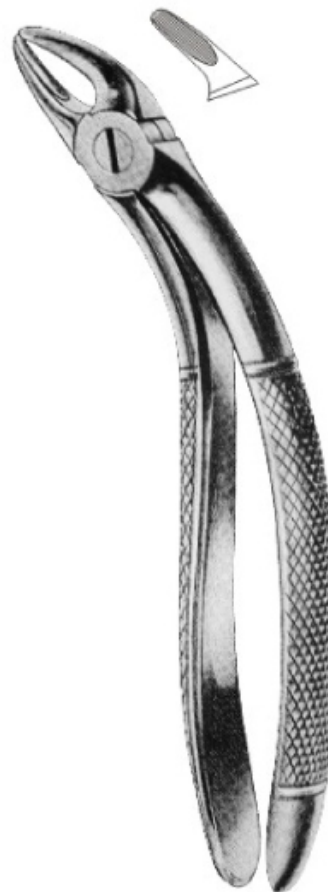

S-0096-00
Hertz

Web: rmasifshan@gmail.com WhatsApp# +923316091300

STANDFOR SURGICAL



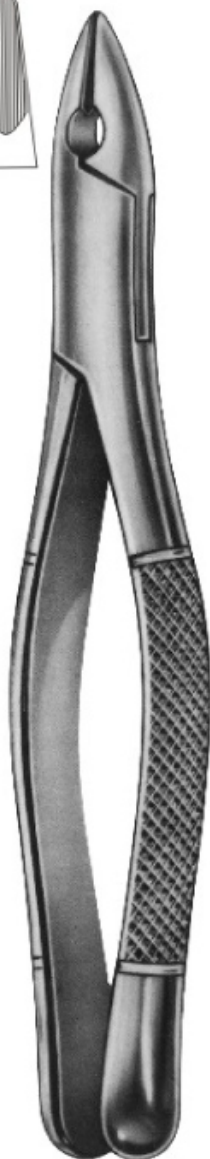

S-0097-01
Fig.1
standard
obere Schneide- und Eckzähne
upper incisors and canines



S-0098-01
Fig. 1A
obere Schneidezähne und Wurzeln
upper incisors and roots



S-0098-02
Fig. 1B
Normal



S-0099-02
Fig. 2
obere und untere Wurzeln
upper and lower roots



Fig. 3
Milwaukee



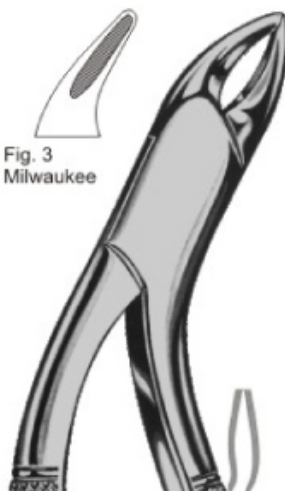

S-0100-03
Fig. 3
Milwaukee



Fig. 3 FS
Woodward



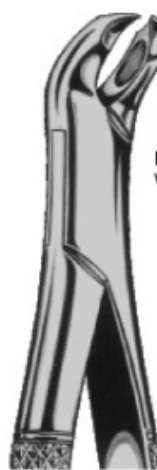

S-0101-3 FS
Fig. 3 FS
Woodward

S-0102-04
Fig. 4
untere und obere Prämolaren
upper and lower premolars

Web: rmasifshan@gmail.com

WhatsAp# +923316091300

STANDFOR SURGICAL



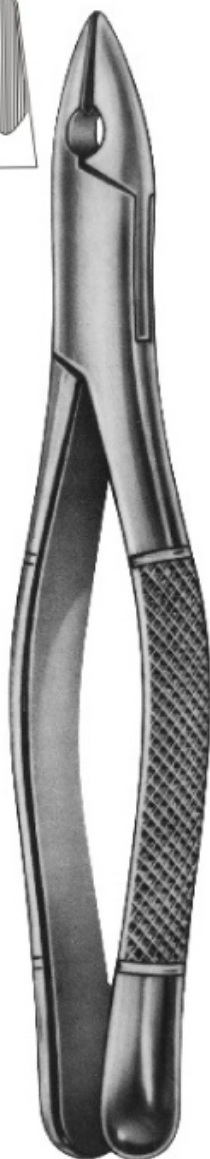

S-0097-01
Fig.1
standard
obere Schneide- und Eckzähne
upper incisors and canines



S-0098-01
Fig. 1A
obere Schneidezähne und Wurzeln
upper incisors and roots



S-0098-02
Fig. 1B
Normal



S-0099-02
Fig. 2
obere und untere Wurzeln
upper and lower roots



Fig. 3
Milwaukee



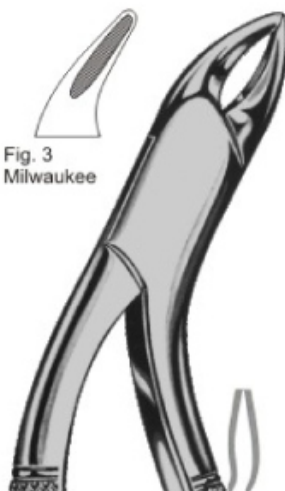

S-0100-03
Fig. 3
Milwaukee



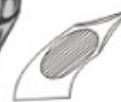

Fig. 3 FS
Woodward



S-0101-3 FS
Fig. 3 FS
Woodward

S-0102-04
Fig. 4
untere und obere Prämolaren
upper and lower premolars

Web: rmasifshan@gmail.com

WhatsAp# +923316091300

STANDFOR SURGICAL



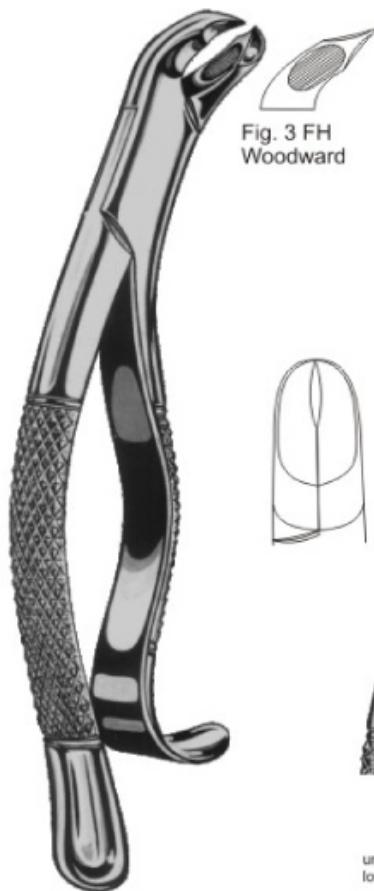

S-0103-3 FH
Fig. 3 FH
Woodward



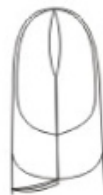

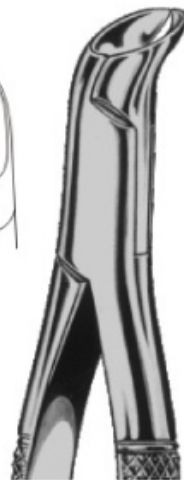

S-0104-05
Fig. 5
untere Weisheitszähne
lower third molars

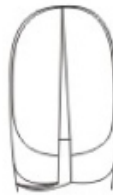

S-0105-06
Fig. 6
untere Molaren, Spaltzange
lower molars, splitting forceps



S-0106-07
Fig. 7
obere Wurzeln
upper roots

STANDFOR SURGICAL



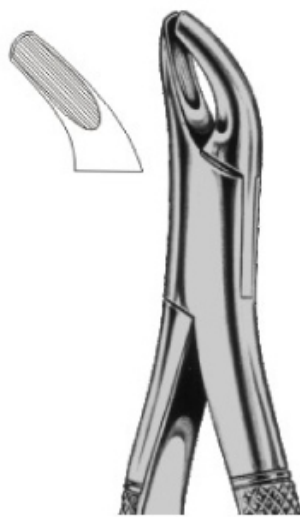

S-0107-08
Fig. 8

obere und untere Molaren
upper and lower molars



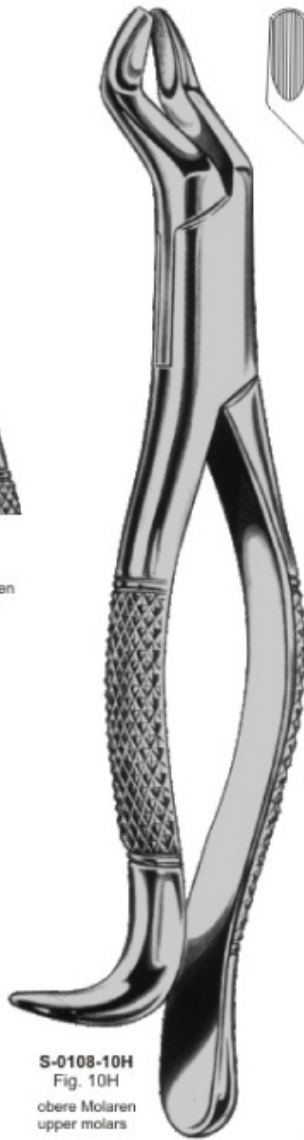

S-0108-10H
Fig. 10H

obere Molaren
upper molars



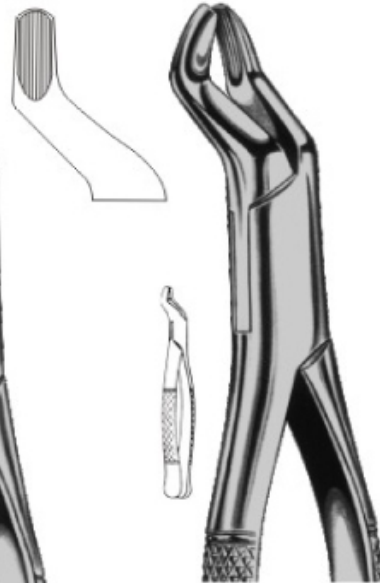

S-0108-10HS
Fig. 10S

obere Molaren
upper molars



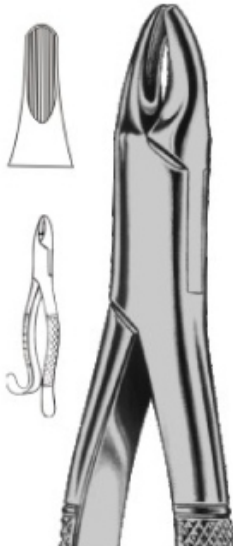

S-0109-13
Fig. 13

obere Schneidezähne
upper incisors



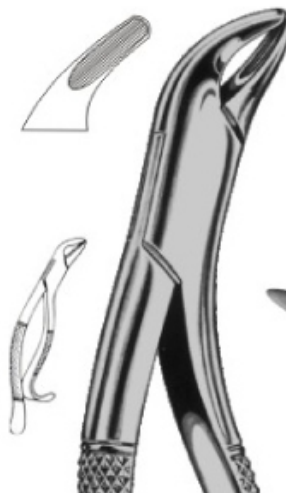

S-0110-14
Fig. 14

untere Schneidezähne
lower incisors

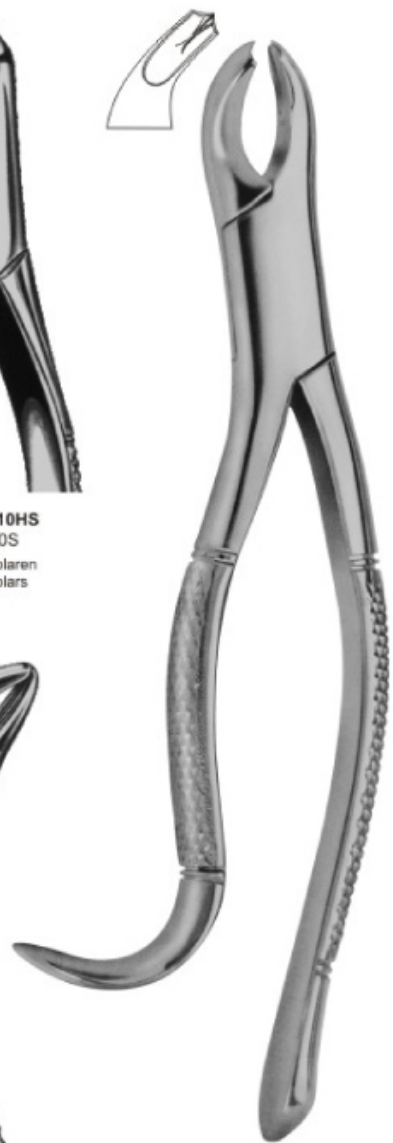

S-0111-15
Fig. 15

Web: rmasifshan@gmail.com

WhatsAp# +923316091300

STANDFOR SURGICAL



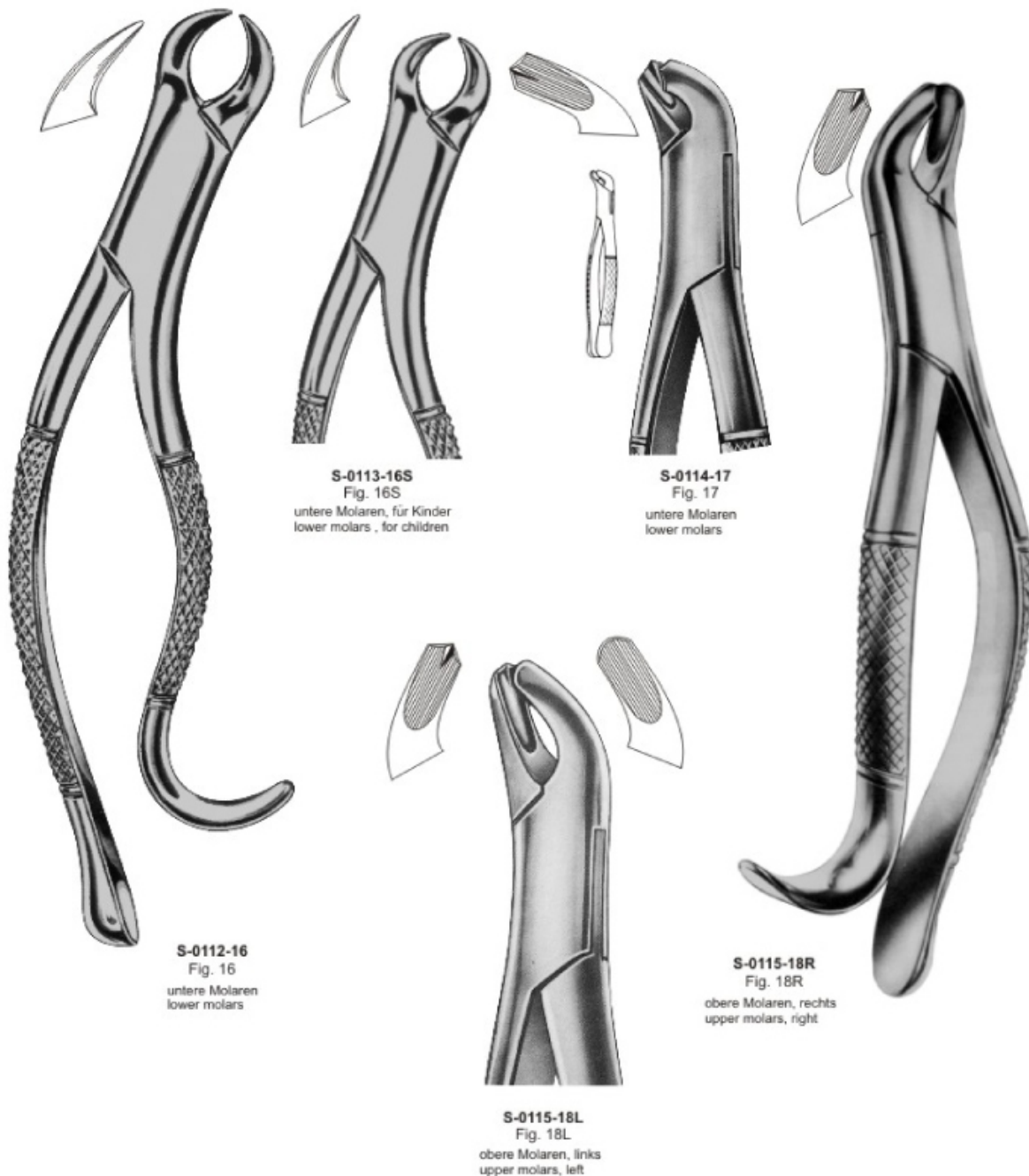

Web: rmasifshan@gmail.com WhatsAp# +923316091300

STANDFOR SURGICAL



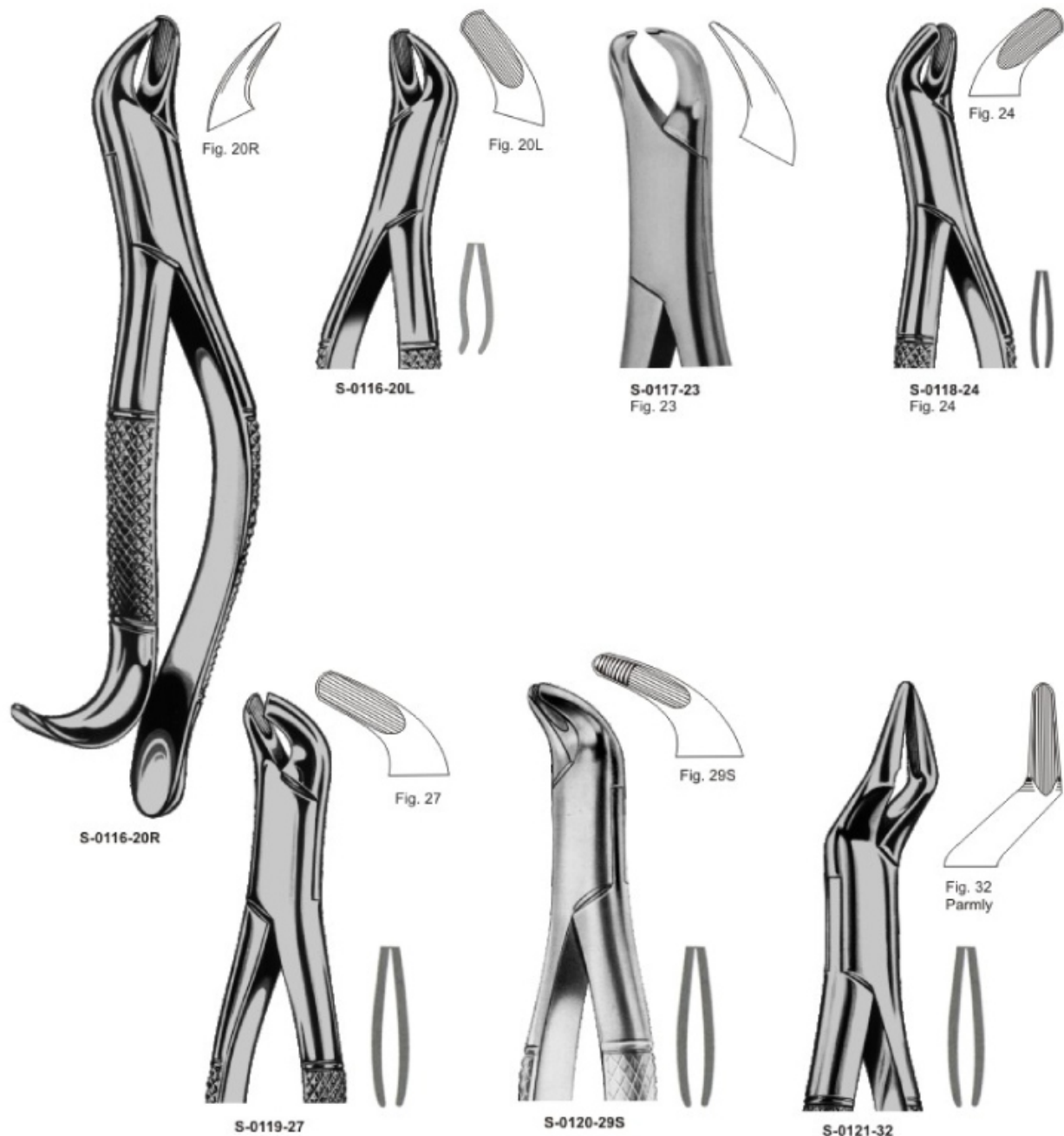

Web: rmasifshan@gmail.com WhatsAp# +923316091300

STANDFOR SURGICAL



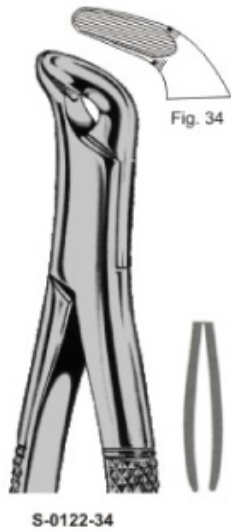

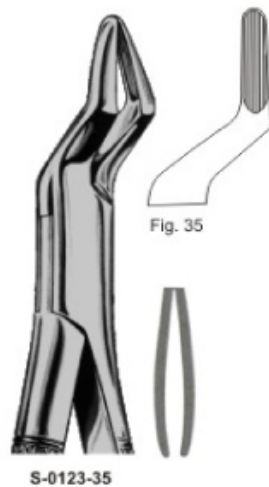

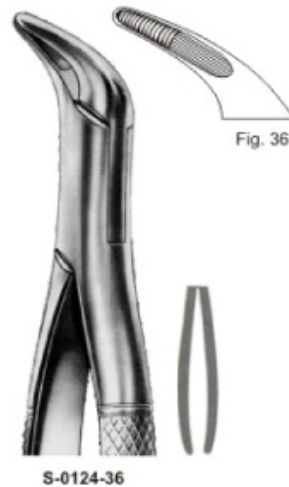

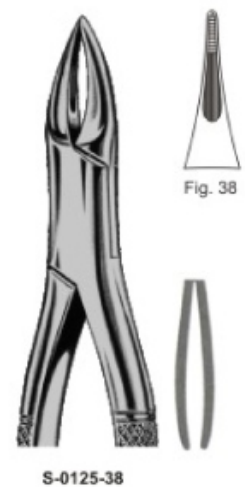

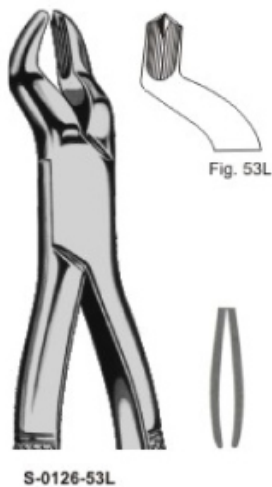

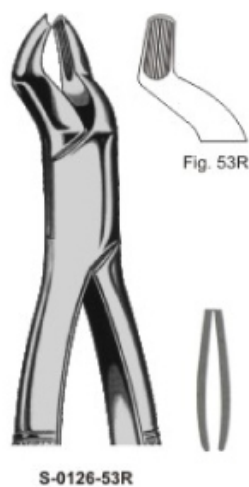

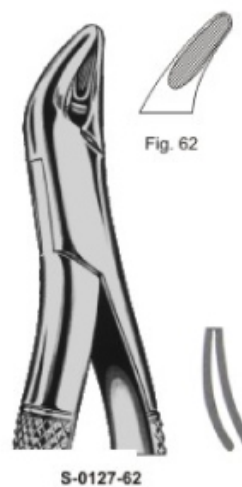

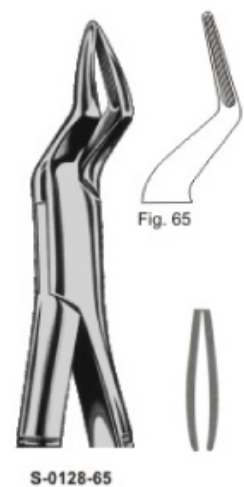

Web: rmasifshan@gmail.com

WhatsAp# +923316091300

STANDFOR SURGICAL



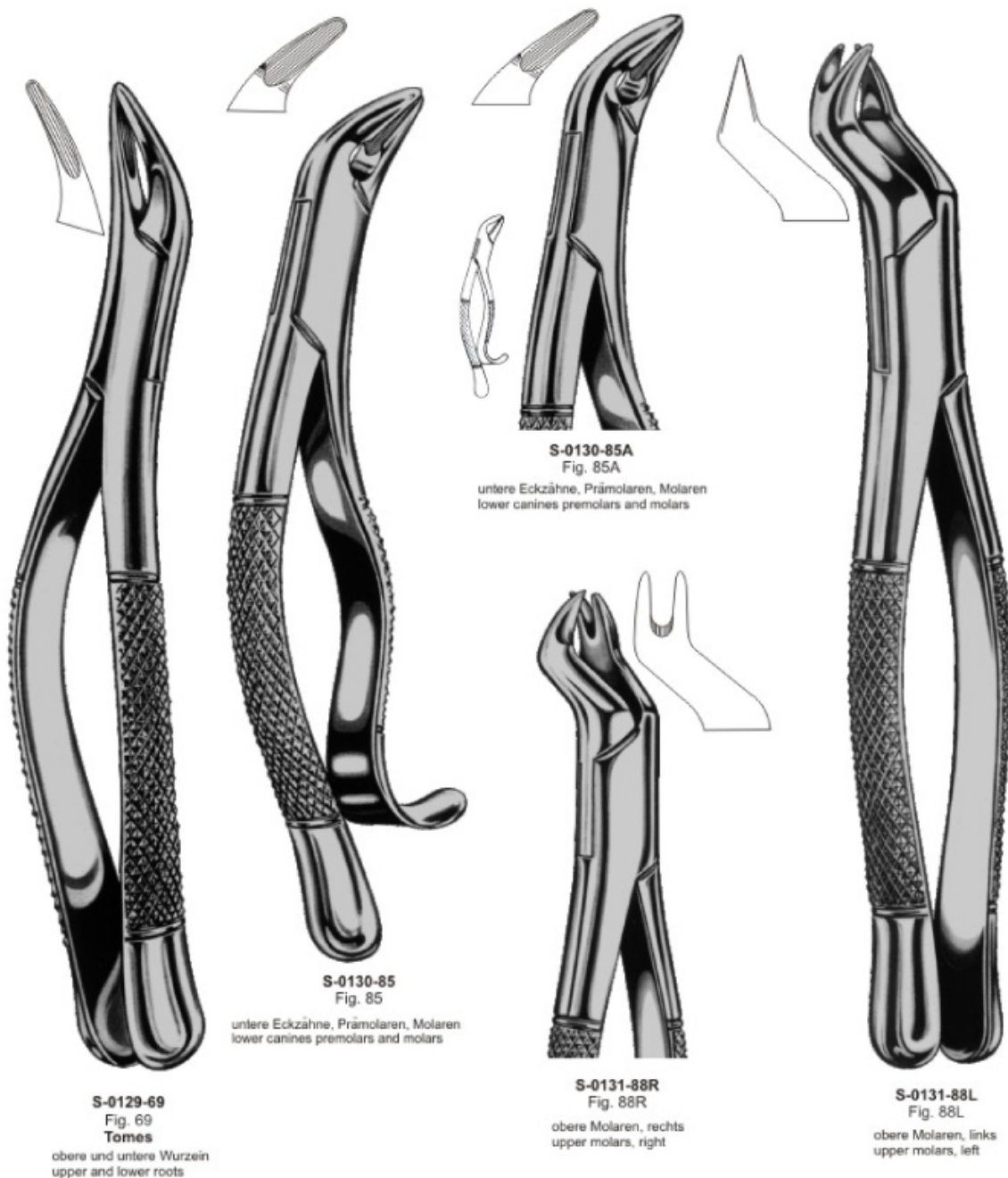

Web: rmasifshan@gmail.com

WhatsAp#+923316091300

STANDFOR SURGICAL



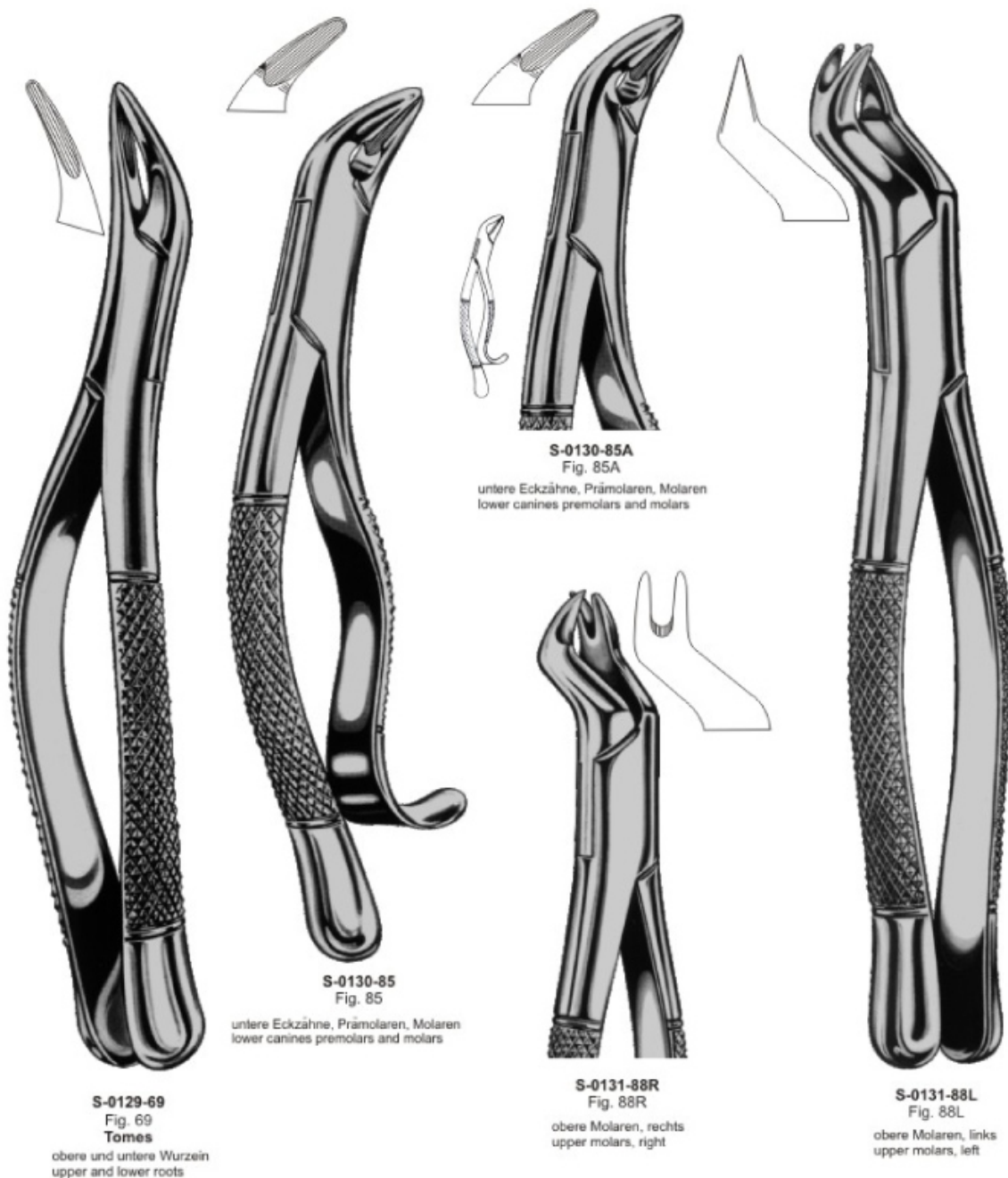

Web: rmasifshan@gmail.com

WhatsAp# +923316091300

STANDFOR SURGICAL



S-0132-99A
Fig. 99A

obere Schneide- und Eckzähne, Prämolaren
upper incisors and canines, premolars

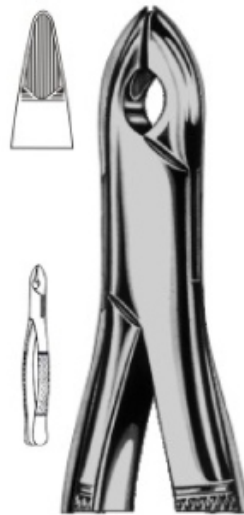

S-0132-99C
Fig. 99C

obere Schneide- und Eckzähne, Prämolaren
upper incisors and canines, premolars
incisivos y caninos, premolares superiores
incisives et canines, premolaires superieures
incisivi e canini, premolari superiori



S-0133-101
Fig. 101
Hull



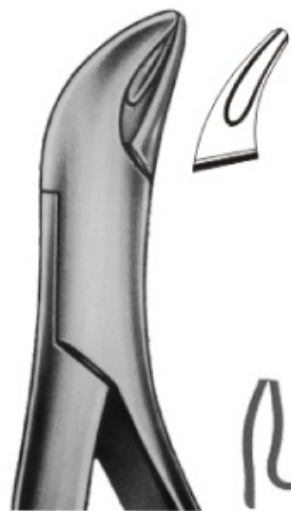

S-0134-103
Fig. 103



S-0135-150
Cohen
universal
universal

STANDFOR SURGICAL



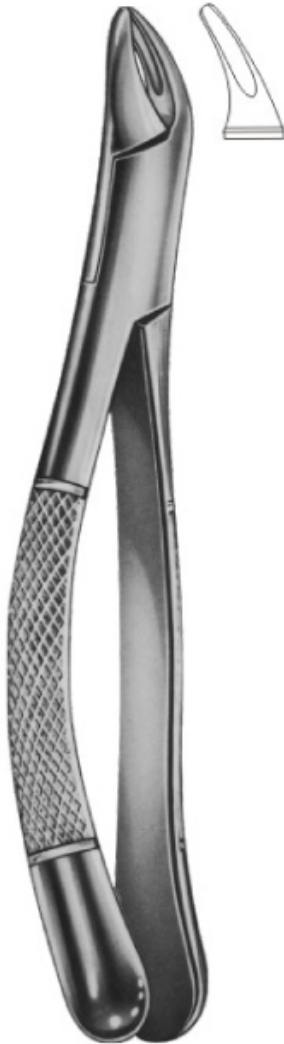

S-0136-150
Fig. 150
Cryer



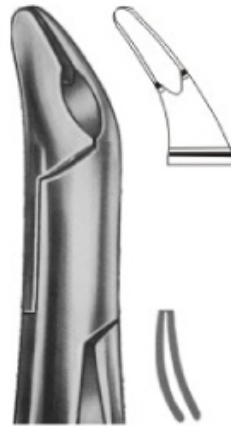

S-0136-150 A
Fig. 150 A
Cryer



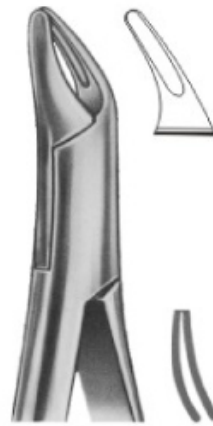

S-0136-150 S
Fig. 150 S
Cryer



S-0137-151
Fig. 151
Cryer



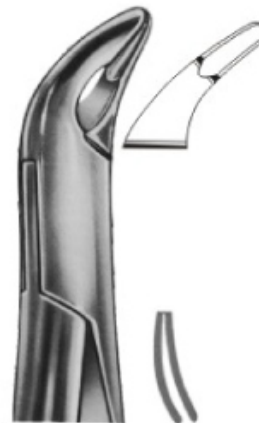

S-0137-151 A
Fig. 151 A
Cryer

S-0137-151 S
Fig. 151 S
Cryer

Web: rmasifshan@gmail.com

WhatsAp# +923316091300

STANDFOR SURGICAL



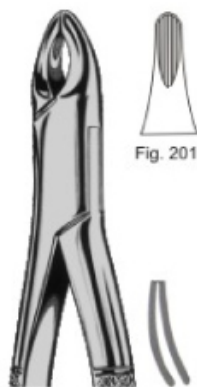

S-0138-201



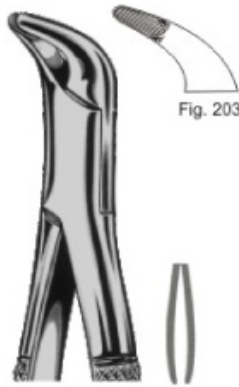

S-0139-203



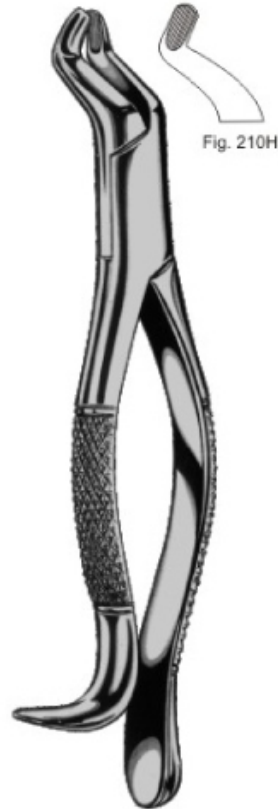

S-0140-210H



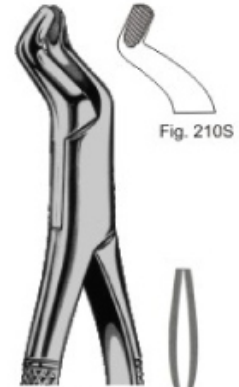

S-0140-210S



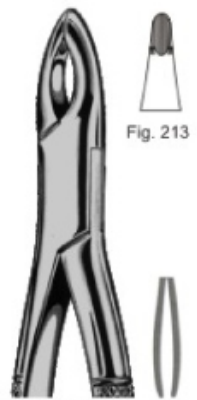

S-0141-213



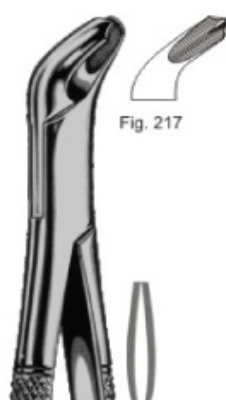

S-0142-217



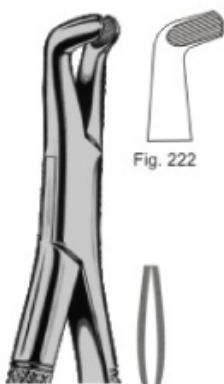

S-0143-222



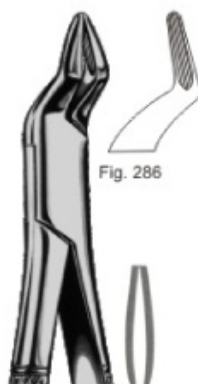

S-0144-286



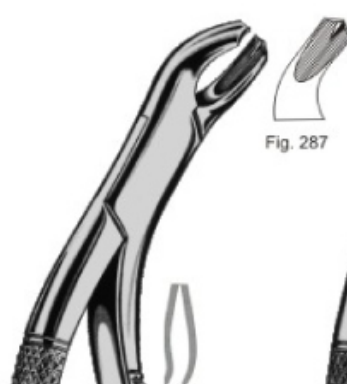

S-0145-287



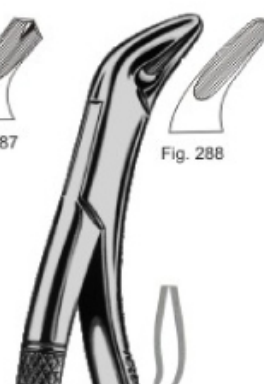

S-0146-287

Web: rmasifshan@gmail.com WhatsApp# +923316091300

STANDFOR SURGICAL



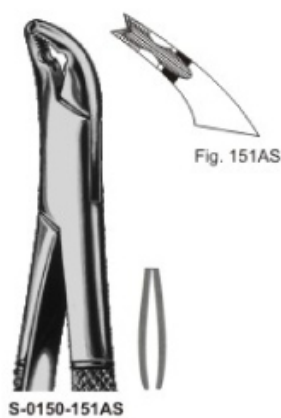

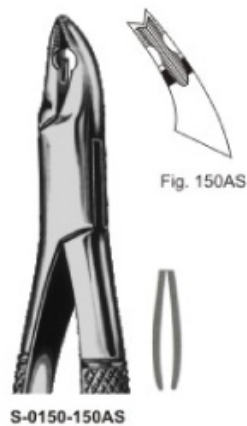

STANDFOR SURGICAL



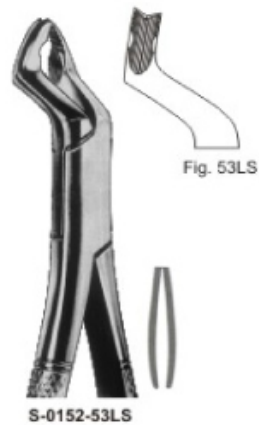

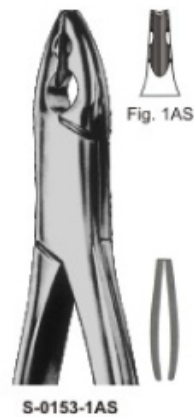

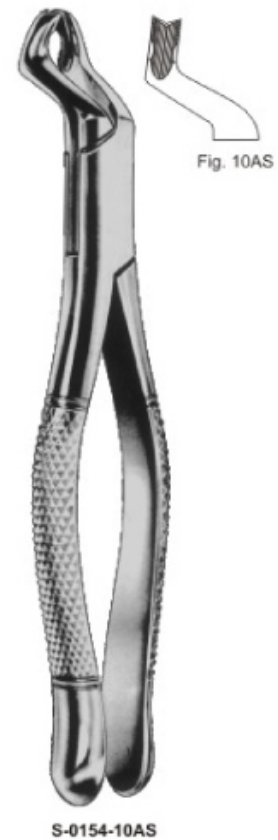

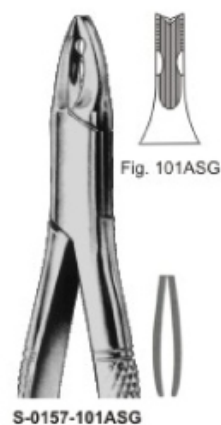

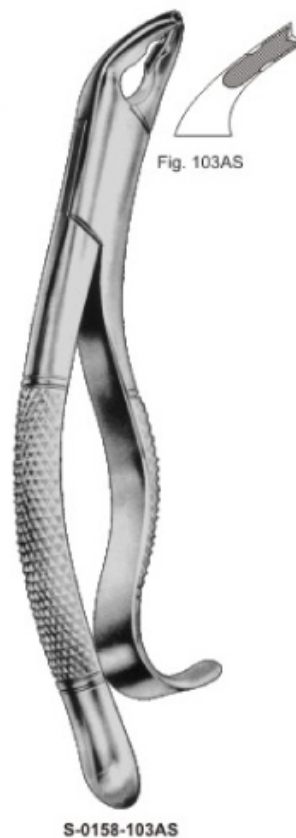

Web: rmasifshan@gmail.com WhatsApp# +923316091300

STANDFOR SURGICAL



S-0160-23S
Fig. 23S
untere Molaren
lower molars

S-0161-23SK
Fig. 23SK
untere Molaren
lower molars



S-0162-17
Fig. 17SK
untere Molaren
lower molars



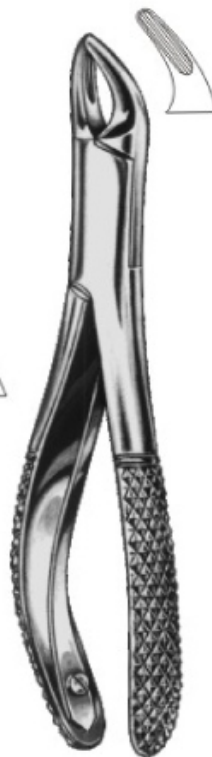

S-0163-150
Fig. 150SK
für obere Zähne und Wurzeln
upper anteriors and roots



S-0164-151
Fig. 151SK
für untere Zähne und Wurzeln
Lower anteriors and roots

Web: rmasifshan@gmail.com

WhatsAp# +923316091300

STANDFOR SURGICAL

With Diamond Dust Coating



S-0165-01
Fig. 01



S-0166-99
Fig. 99



S-0167-00

Web: rmasifshan@gmail.com WhatsApp# +923316091300

STANDFOR SURGICAL

With Diamond Dust Coating



S-0168-17
Fig.17



S-0169-53L
Fig.53L



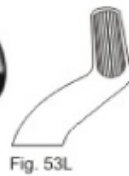

Fig. 53L



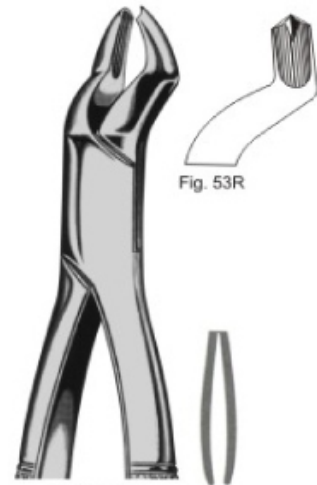

S-0169-53R
Fig.53R



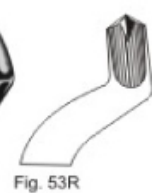

Fig. 53R



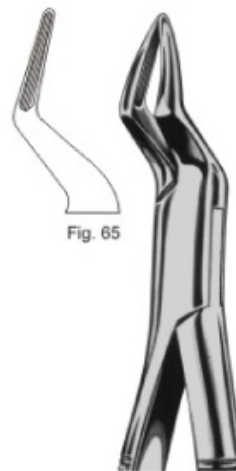

S-0170-65
Fig.65

Fig. 65

Web: rmasifshan@gmail.com WhatsAp#+923316091300

STANDFOR SURGICAL

With Diamond Dust Coating



S-0171-69
Fig. 69
Upper and Lower
Fragments and Roots



S-0172-150
Fig. 150
Upper Incisors, Cuspids
Bicusps and Roots; Universal



S-0173-151
Fig. 151
Lower Incisors, Cuspids
Bicusps and Roots; Universal



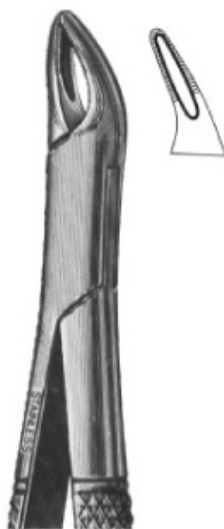

S-0172-150S
Fig. 150S
Pedo, Upper Primary
Teeth and Roots; Universal



S-0173-151S
Fig. 151S
Pedo, Lower Primary
Teeth and Roots; Universal

Web: rmasifshan@gmail.com

WhatsAp# +923316091300

STANDFOR SURGICAL



S-0175-01
Fig. 1
obere Schneide- und Eckzähne
upper incisors and bicusps



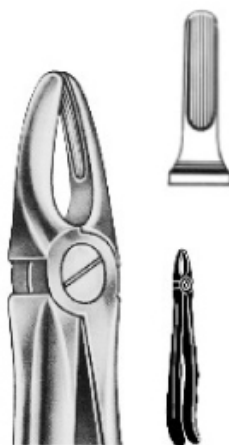

S-0176-02
Fig. 2
Obere Schneide- und Eckzähne
upper incisors and bicusps



S-0177-04
Fig. 4
Untere Schneide- und Eckzähne
lower incisors and bicusps



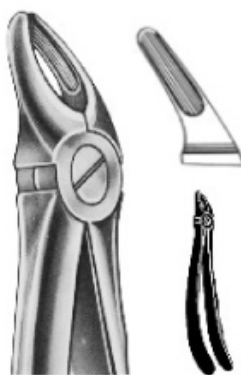

S-0178-07
Fig. 7
Untere Prämolaren
lower premolars



S-0179-13
Fig. 13
Untere Prämolaren
lower premolars

STANDFOR SURGICAL



S-0180-17
Fig. 17
Obere Molaren, rechts
upper molars, right



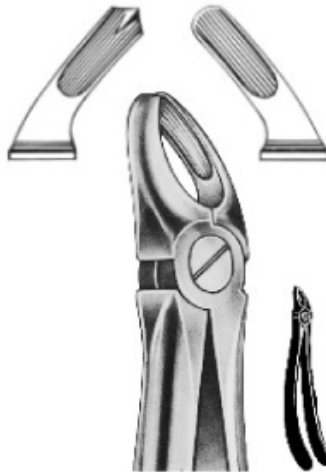

S-0181-18
Fig. 18
Obere Molaren, links
upper molars, left



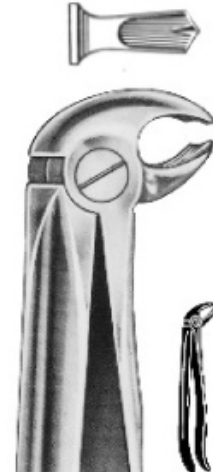

S-0182-22
Fig. 22
untere Molaren
lower molars

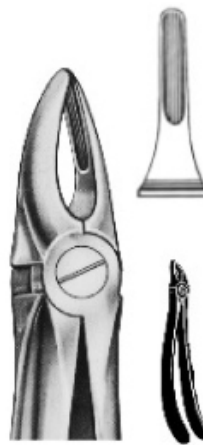

S-0183-29
Fig. 29
Obere Schneidezähne und Wurzeln
upper incisors and roots



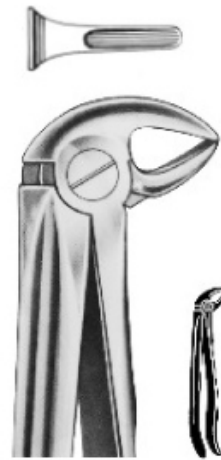

S-0184-33
Fig. 33
Untere Wurzeln
lower roots

STANDFOR SURGICAL



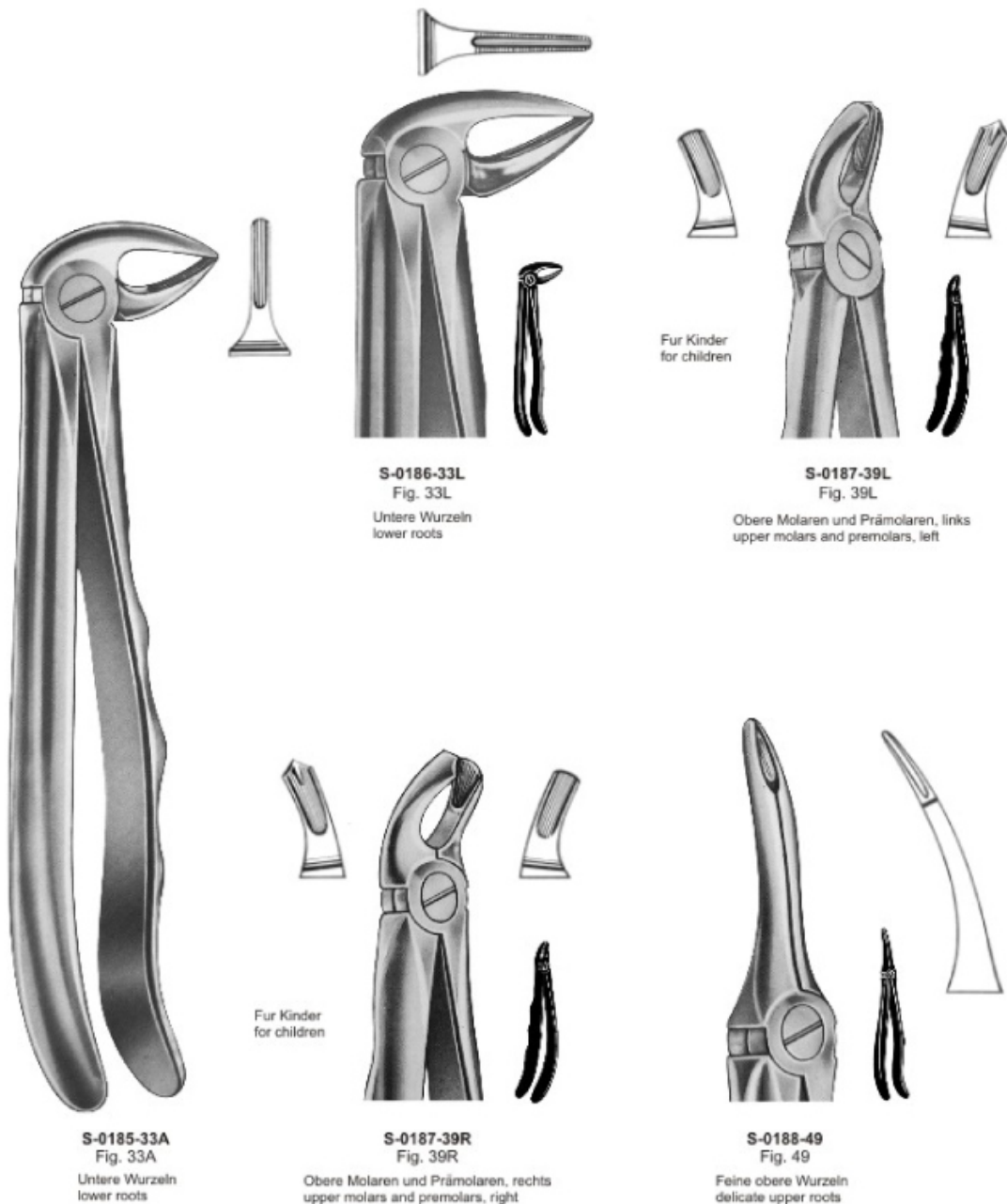

STANDFOR SURGICAL



S-0189-51
Fig. 51
Obere Wurzeln
upper roots



S-0189-51A
Fig. 51A
Obere Wurzeln
upper roots



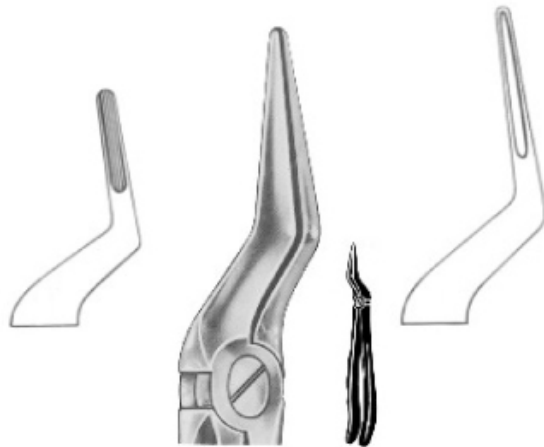

S-0189-51L
Fig. 51 L
Obere Wurzeln
upper roots



S-0190-67
Fig. 67
Obere Weisheitszähne
upper wisdoms



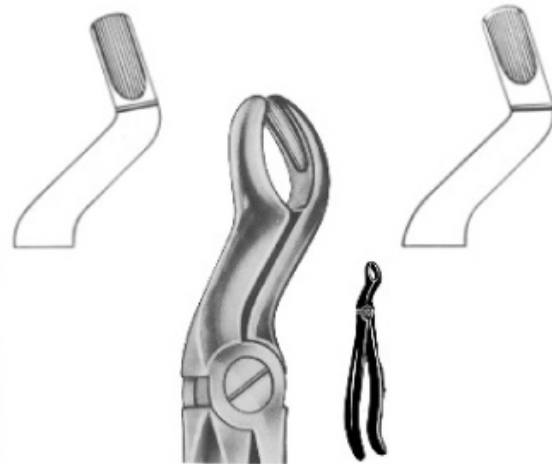

S-0190-67A
Fig. 67 A
Obere Weisheitszähne
upper wisdoms

Web: rmasifshan@gmail.com

WhatsAp# +923316091300

STANDFOR SURGICAL



S-0191-73
Fig. 73
Untere Molaren
lower molars



S-0192-74
Fig. 74

Untere Wurzeln, Schneide- und Eckzähne
lower roots, incisors and bicusps



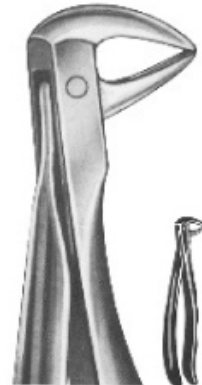

S-0193-74N
Fig. 74N

Untere Wurzeln, Schneide- und Eckzähne
lower roots, incisors and bicusps



S-0194-79
Fig. 79

Untere Weisheitszähne
lower wisdoms

STANDFOR SURGICAL



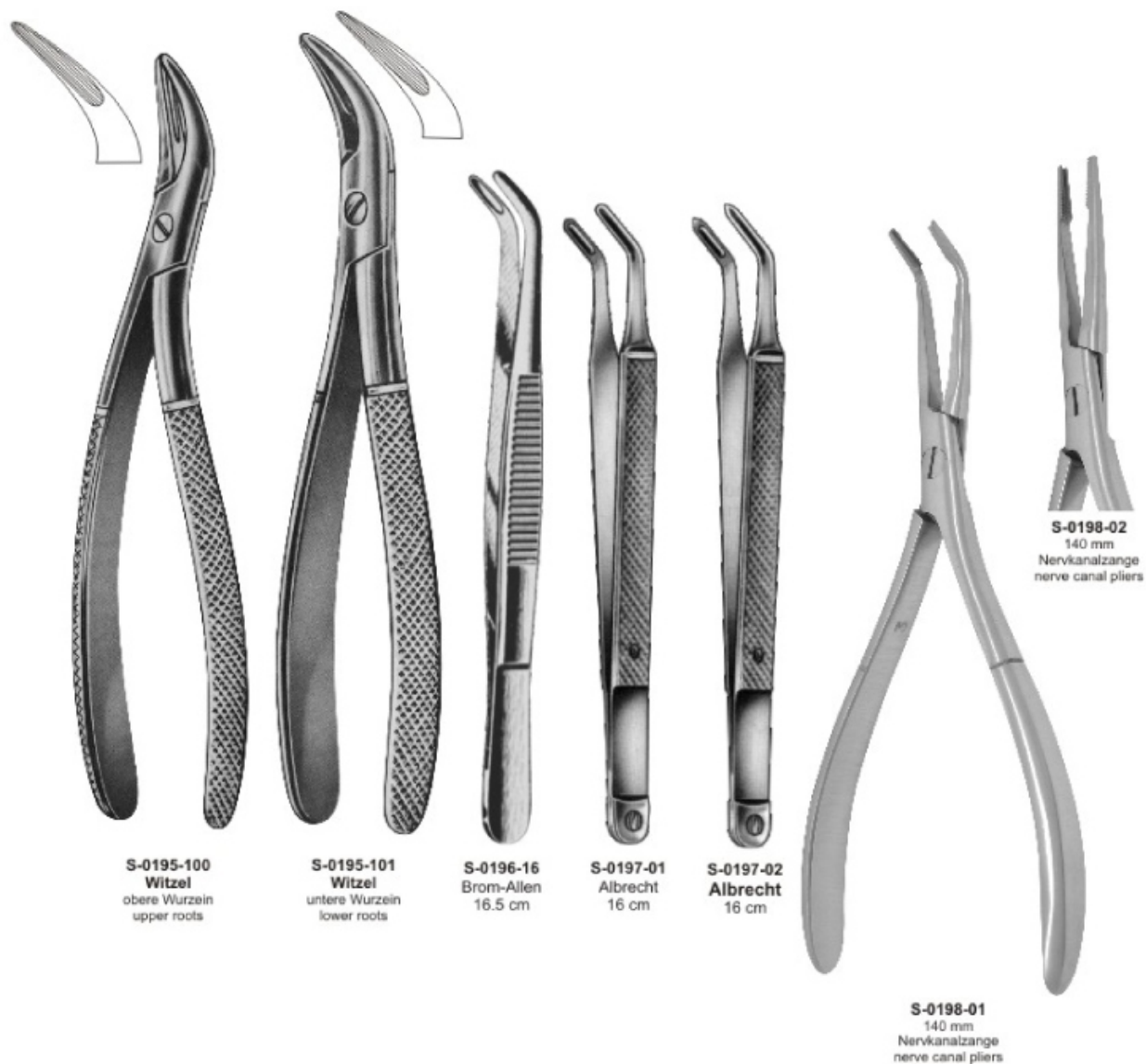

Web: rmasifshan@gmail.com

WhatsAp# +923316091300

STANDFOR SURGICAL



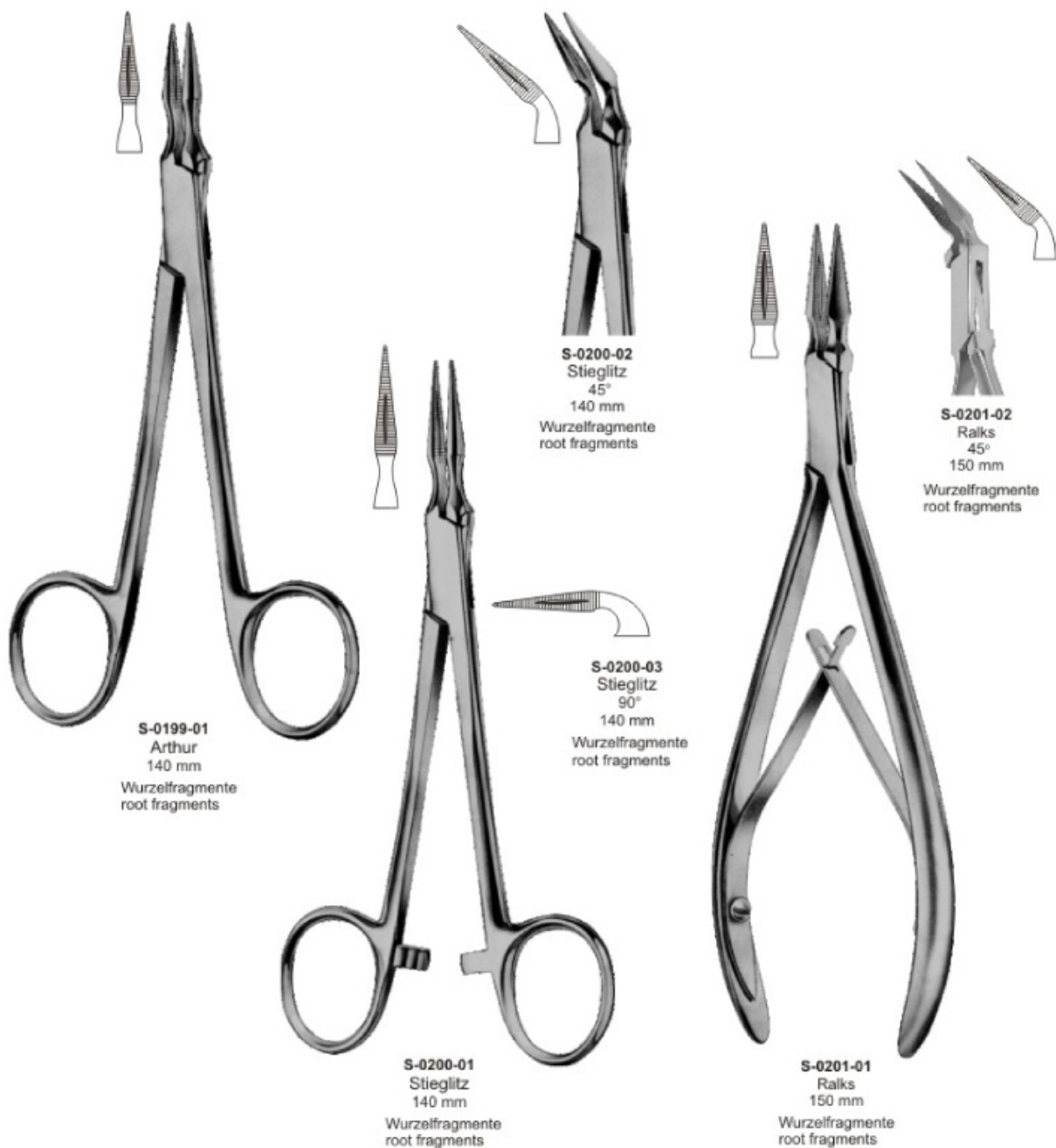

Web: rmasifshan@gmail.com WhatsAp# +923316091300